Supplementary material to article by A. Bygum et al. "Generalized and Naevoid Epidermolytic Ichthyosis in Denmark: Clinical and Mutational Findings"



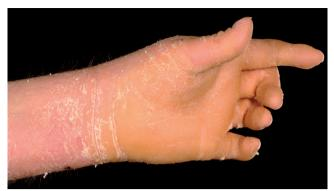

Fig. S4. Severe palmoplantar keratoderma with contractures (patient XV).