Supplementary material to article by T. Murata et al. "Reactivation of Herpes Simplex Virus and Cytomegalovirus in a Case of Thymomaassociated Graft-versus-host Disease-like Erythroderma"

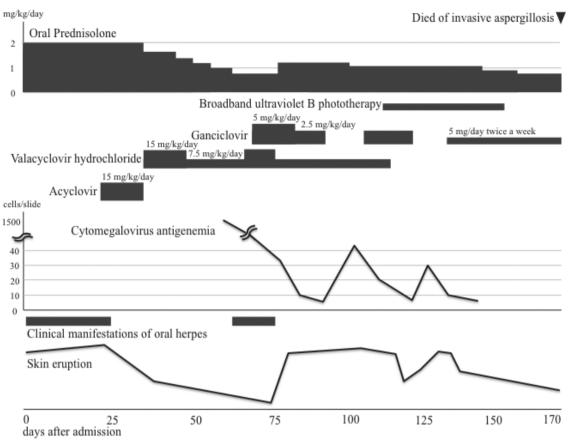

Fig. S1. Clinical course of the patient.