Supplementary material to article by H.-S. Yoon et al. "Long-term Topical Oestrogen Treatment of Sun-exposed Facial Skin in Post-menopausal Women Does Not Improve Facial Wrinkles or Skin Elasticity, But Induces Matrix Metalloproteinase-1 Expression"



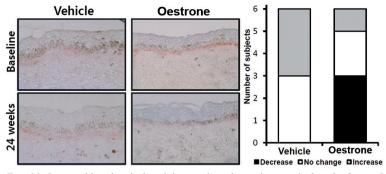

*Fig. S1.* Immunohistochemical staining against the amino-terminal end of type I procollagen using SP1.D8 antibody (original magnification  $\times$  200). The figures on the left are representative of biopsies taken from 6 subjects in each group. A graph on the right represents the change from baseline in type I procollagen expression at 24 weeks. No decrease in type I procollagen protein expression was observed in all vehicle-treated subjects.