Supplementary material to article by A. Diociaiuti et al. "Early Immunopathological Diagnosis of Ichthyosis with Confetti in Two Sporadic Cases with New Mutations in Keratin 10"



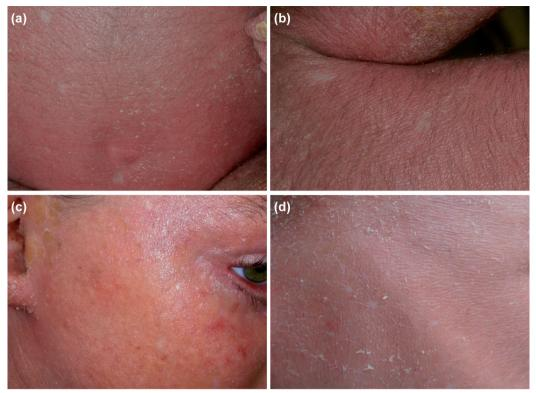

*Fig. S3.* Normal-appearing skin spots of the abdomen (a) and back (b) of Case 1. Similar spots of smaller size are also present on the face (c) and back (d) of Case 2. Also note the marked hypertrichosis of the back of Case 1.