Supplementary material to article by S. Seidenari et al. "High Magnification Digital Dermoscopy of Basal Cell Carcinoma: A Monocentric Study on 400 cases"

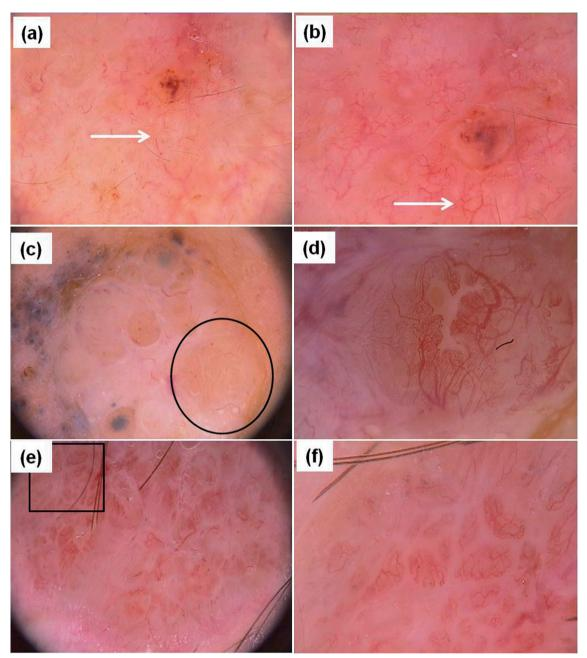

*Fig. S2.* Arborising and hairpin vessels in basal cell carcinoma visible at a 50–70-fold magnification. 30-fold magnification (a); 20 fold magnification (c, e); 70 fold magnification (b, d, f).