Supplementary material to article by A. Asahina et al. "Pemphigoid Nodularis with Diverse IgG, IgA and IgE Antibodies Showing Neutrophilic Papillary Microabscesses"

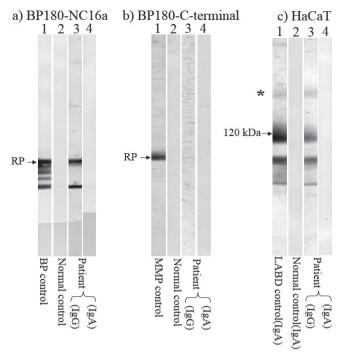

Fig. S2. Immunoblotting detected IgG, but not IgA, antibodies reactive with the recombinant protein (RP) of BP180 NC16a domain (a), while no reactivity was found to the RP of BP180 C-terminal domain (b). Immunoblotting using concentrated culture supernatant of HaCaT cells detected IgG, but not IgA, antibodies to the 120 kDa LAD-1 (c). The bands depicted by * indicate a nonspecific reaction. MMP: mucous membrane pemphigoid; BP: bullous pemphigoid; LABD: linear IgA bullous dermatosis.