Supplementary material to article by A. Kakizaki et al. "Comparison of CD163⁺ Macrophages and CD206⁺ Cells in Lesional Skin of CD30⁺ Lymphoproliferative Disorders of Lymphomatoid Papulosis and Primary Cutaneous Anaplastic Large-cell Lymphoma"

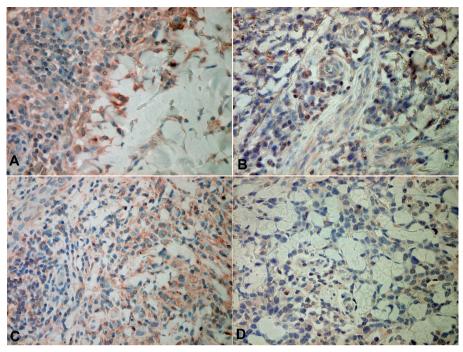

Fig. S2. Paraffin-embedded tissue samples from patients with (A, C) lymphomatoid papulosis and (B, D) primary cutaneous anaplastic large-cell lymphoma were deparaffinized and stained with (A, B) anti-PD-L1 or (C, D) anti-CCL18 antibodies. Sections were developed with liquid permanent red. (Original magnification (A–D) ×400).