Supplementary material to article by J.A. Halvorsen and W. Aasebø "Oral Tacrolimus Treatment of Pruritus in Prurigo Nodularis"



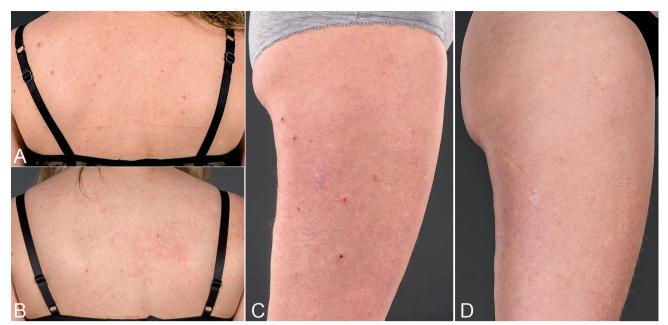

Fig. S1. (A) Upper back and (C) right lateral thigh prior to treatment on day 11. (B) Upper back and (D) right lateral thigh after treatment on day 70.