Supplementary material to article by G. A. Lombardo et al. "Paraneoplastic Epidermolysis Bullosa Acquisita Associated with Thyroid Carcinoma"

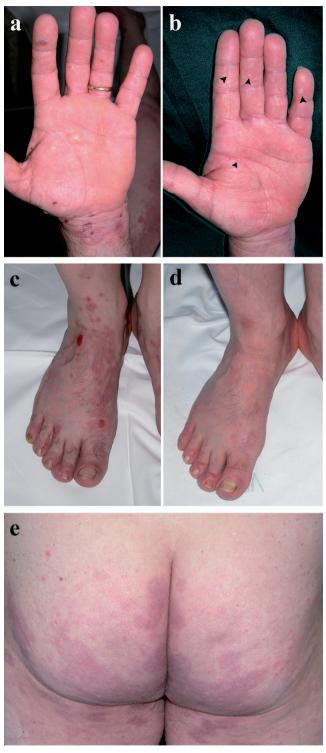

*Fig. S1.* Clinical findings before and after thyroidectomy. (a) Serous and sero-haemorrhagic blisters and erosions of the palmar aspect of the right hand and the flexural aspect of the wrist. (b) Complete resolution of hand lesions after thyroidectomy with residual milia (*arrowheads*). (c) Blisters (*arrowheads*) and erosions on erythematous skin of the right foot. (d) Complete resolution of foot lesions after thyroidectomy. (e) Complete resolution of urticarial-like plaques of the buttocks after thyroidectomy with residual hyperpigmentation.