Supplementary material to article by I. C. Janse et al. "Skin-Tissue-sparing Excision with Electrosurgical Peeling: A Prospective Case Series on Surgery in Hidradenitis Suppurativa"



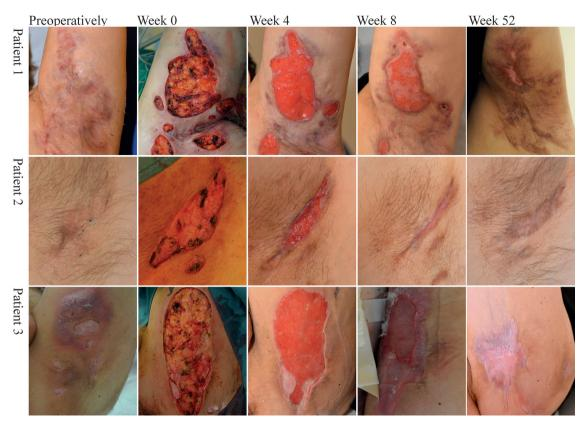

Fig. S1. Clinical course of wound healing. Patient 1: axilla, 49-year-old female, Hurley stage III. Patient 2: axilla, 47-year-old male, Hurley stage III. Patient 3: groin, 46-year-old male, Hurley stage III.