Supplementary material to article by L. Shi et al. "Comparison of 5-Aminolevulinic Acid Photodynamic Therapy and Clobetasol Propionate in Treatment of Vulvar Lichen Sclerosus"



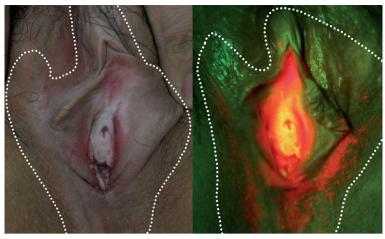

*Fig. S2.* Gross and fluorescence images of a typical vulvar lichen sclerosus (VLS) lesion. Dotted lines indicate the distribution of the VLS lesion prior to treatment.