

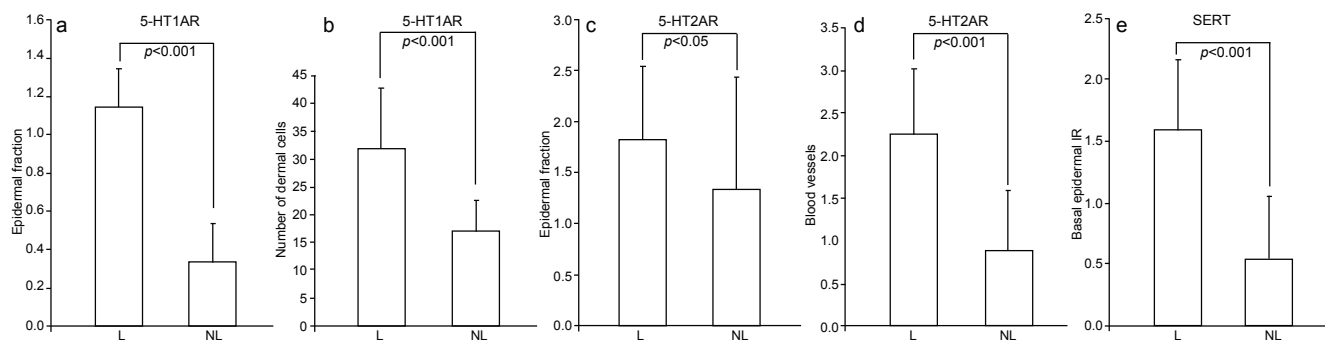


Fig. S1. (a) Epidermal positive 5-HT1AR fraction, (b) number of 5-HT1AR-positive dermal inflammatory cells, (c) epidermal positive 5-HT2AR fraction, (d) 5-HT2AR-positive vessels, and (e) basal epidermal SERT immunoreactivity in lesional and non-lesional atopic dermatitis (AD) skin. L: lesional; NL: non-lesional.