Supplementary material to article by M. Akahoshi-Ikeda et al. "A Case of Pyoderma Gangrenosum in a Patient with Rheumatoid Arthritis Treated with Abatacept"

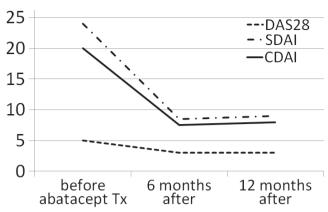

Fig. S1. Change in disease activity of rheumatoid arthritis after the start of abatacept. The disease activity of rheumatoid arthritis before and after the first administration of abatacept are shown, as assessed by the Disease Activity Score (DAS28), Clinical Disease Activity Index (CDAI), and Simplified Disease Activity Index (SDAI).