Supplementary material to article by T. Miyauchi et al. "Extensive Erythema and Hyperkeratosis on the Extremities and Lumbar Area as an Unusual Manifestation of Nagashima-type Palmoplantar Keratosis"

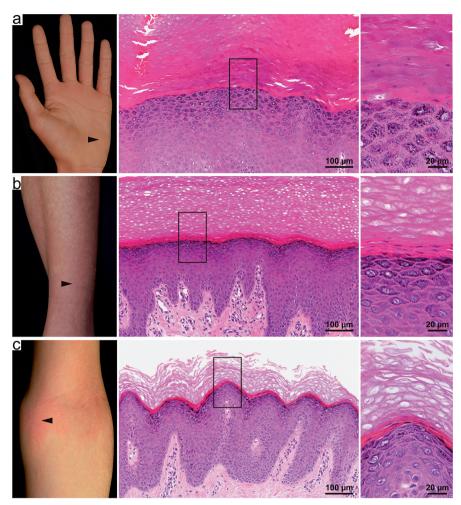

*Fig. S1.* Skin biopsy sites (*left-hand panels*) and histological features (*middle and right-hand panels*). Histology of lesional skin sampled from (a) the palm, (b) lower leg and (c) cubital fossa shows hyperkeratosis, acanthosis and hypergranulosis (haematoxylin and eosin, original magnification ×100). Higher magnification (*right-hand panels*) highlights parakeratosis in the lower layers of the stratum corneum (original magnification ×400). Arrowheads (*left-hand panels*) indicate the sites of skin biopsy.