Supplementary material to article by T. Miyauchi et al. "Extensive Erythema and Hyperkeratosis on the Extremities and Lumbar Area as an Unusual Manifestation of Nagashima-type Palmoplantar Keratosis"



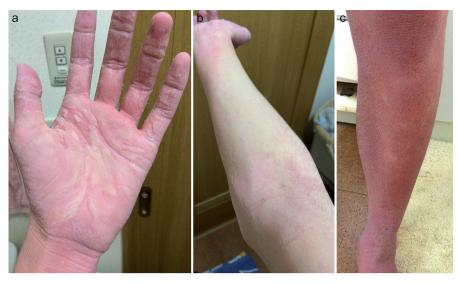

*Fig. S3.* Whitish spongy change upon water exposure in the affected skin. (a) The patient's palm shows the white, spongy appearance after bathing. (b, c) Similar change is observed in the affected skin on (b) the cubital fossa and (c) the lower leg after bathing.