Supplementary material to article by M. Kim et al. "Eruptive Melanocytic Naevi Caused by Radotinib Therapy in 10 Patients with Chronic Myeloid Leukaemia"

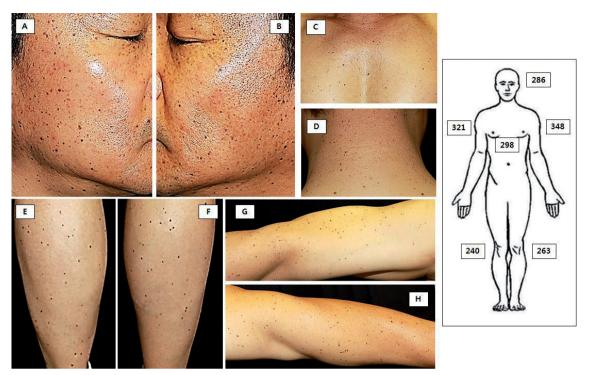

Fig. S1. Eruptive melanocytic naevi (EMN) on (A, B) the face, (C) chest, (D) neck, (E, F) lower legs, and (G, H) arms of case 5, who had 1,756 EMN.