Supplementary material to article by M. Kim et al. "Eruptive Melanocytic Naevi Caused by Radotinib Therapy in 10 Patients with Chronic Myeloid Leukaemia"

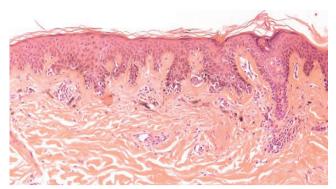

Fig. S2. Histopathology of a macule from the face of case 1 (haematoxylin and eosin (H&E), original magnification  $\times 100$ ).