Supplementary material to article by A. Toksoy et al. "Facial Swelling and Hydroa Vacciniforme-like Skin Lesions in Epstein-Barr Virus-associated T-cell Lymphoproliferation with Subsequent Development of Lymphoma"

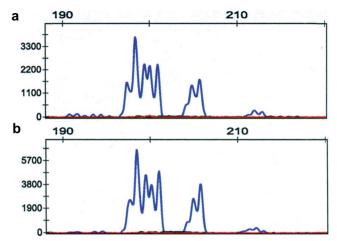

Fig. S2. DNA extracted from paraffin sections (a) of the upper lip and (b) intraocular angle were used for clonality analysis of Epstein-Barr virus clonality. 198-bp, 201-bp and 206-bp oligoclonal peaks were detected in both fractions.