Supplementary material to article by H. H. Kwon et al. "Combined Fractional Treatment of Acne Scars Involving Non-ablative 1,550-nm Erbium-glass Laser and Micro-needling Radiofrequency: A 16-week Prospective, Randomized Split-face Study"

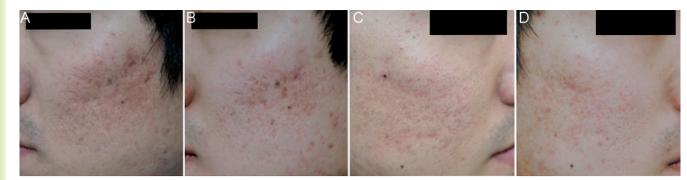

**Fig. S1. Clinical photographs of another patient treated by both therapeutic modalities.** (A, B) combination regimen-treated side of the face. (C, D) Non-ablative fractional laser (NAF)-treated side of the face. (A, C) Before treatment. (B, D) Eight weeks after 3 sessions of treatment.

ActaDV

Acta Derm Venereol 2017