Supplementary material to article by M. El Hachem et al. "Phenotypic Features of Epidermolysis Bullosa Simplex due to KLHL24 Mutations in 3 Italian Cases"

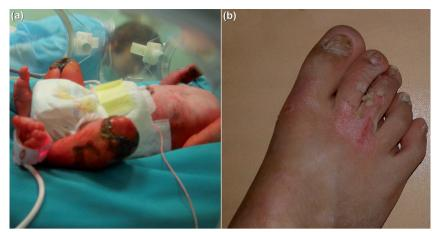

Fig. S3. (a) Large areas of denuded skin on the legs and knees at birth; (b) residual skin fragility and toenail dystrophy, with nail plate ridging, onycholysis, and subungual hyperkeratosis at the age of 3 years.