Supplementary material to article by L. Qu et al. "Whole Exome Sequencing Identified a Novel Mutation of the RHBDF2 Gene in a Chinese Family of Tylosis with Esophageal Cancer"

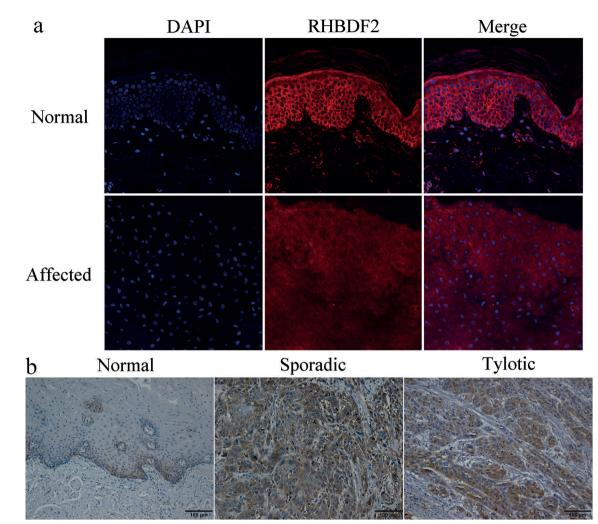

Fig. S1. (a) Immunofluorescence staining of a normal control and the proband's plantar skin (magnification, ×200). (b) Immunohistochemical staining of a normal esophagus, a sporadic squamous esophageal cancer and the proband's esophageal cancer tissue. Scale bars represent 100 μ m. (magnification, $\times 200$).