Ichthyosis with Confetti Inherited from a Mosaic Father

Kristine A. U. PALLESEN¹, Ole CLEMMENSEN², Judith FISCHER³, Jens Michael HERTZ⁴ and Anette BYGUM¹ Departments of ¹Dermatology and Allergy Centre, ²Clinical Pathology and ⁴Clinical Genetics, Odense University Hospital, DK-5000 Odense, Denmark, and ³Institute for Human Genetics, Medical Center – University of Freiburg, Freiburg, Germany. E-mail: Kristine_pallesen@ hotmail.com

Accepted Aug 23, 2017; Epub ahead of print Aug 23, 2017

Ichthyosis with confetti (IWC), also known as congenital reticular ichthyosiform erythroderma (CRIE) or ichthyosis variegata, is an autosomal dominant form of congenital ichthyosis. It is extremely rare, with fewer than 50 cases reported in the world literature (1–7).

Children are born as collodion babies or with ichthyosiform erythroderma. Later in childhood, the classic confetti-like spots of healthy-looking wild-type skin develop due to revertant mosaicism, which are clues to the diagnosis. Histopathological examination of a skin biopsy will show very characteristic vacuolar changes of the

keratinocytes in the superficial epidermis. The

diagnosis can be confirmed by genetic analysis.

keratinocytes in the upper spinous zone, but not confluent and without clumping of keratohyalin granules). The histopathology, however, was not diagnostic for either of these conditions. A skin biopsy from the daughter revealed the same characteristic vacuolar changes of the superficial keratinocytes, but with much less hyperkeratosis. No definitive diagnosis was made.

A diagnosis of IWC was suggested, based on clinical background, and the biopsies from both patients were reviewed. The changes in the biopsies were found to be identical and diagnostic of IWC (Fig. S1¹).

¹https://doi.org/10.2340/00015555-2776

CASE REPORTS

A collodion baby (**Fig. 1**A) was born at term. She persistently had scaly erythroderma, palmoplantar keratoderma, nail dystrophy and malformed pinnae, ectropion and mammillae hypoplasia. At the age of 2 years it was evident that she had hypotrichosis on the scalp, sparse eyebrows and eyelashes, and moderate hypertrichosis on the body. At the age of 3 years small pale confetti-like spots appeared on her skin (Fig. 1B). She was persistently growth retarded, with length approximately -3 SD. Sequencing of genomic DNA extracted from peripheral blood lymphocytes demonstrated a *KRT10* mutation: c.1374-1G>A in intron 6, in heterozygous form.

The patient's father was 45 years of age, and had acral linear hyperkeratosis and palmoplantar keratoderma (Fig. 1C). In childhood he had been wrongly diagnosed and published as having incontinentia pigmenti (8); however, at that time no genetic data were available. Later on the following diagnoses were considered based on clinical and histopathological features: naevus unius lateris, ichthyosis hystrix, and linear porokeratosis. His skin at birth was described by his parents to be oedematous with occasional blistering. He subsequently developed palmoplantar keratoderma and patchy keratotic plaques and Blaschko-linear verrucous hyperkeratosis on his extremities.

Several skin biopsies from the father had been taken over the years from the verrucous, linear lesions and the palmoplantar keratoderma. Some of these biopsies were available for review, and showed essentially similar changes, such as features of porokeratosis (papillomatosis, hyperkeratosis with cornoid lamellar changes and vacuolar changes of keratinocytes in the decreased granular layer), as well as features of epidermolytic hyperkeratosis/ichthyosis hystrix (vacuolar changes of

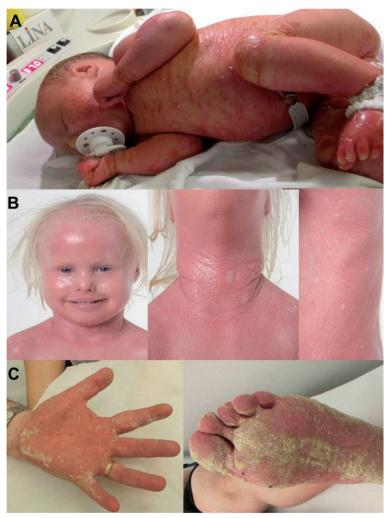

Fig. 1. Clinical features. (A) Index patient who presented as a collodion baby at birth and (B) 3 years later with ichthyosis with confetti. (C) Mosaic father presenting with Blaschko-linear verrucous and patchy hyperkeratosis as well as palmoplantar keratoderma. A written permission from the parents is given to publish these photos.

Acta Dermato-Venereologica

Mutation analysis was performed on DNA extracted from additional biopsies from affected and unaffected skin of the father, which showed the same *KRT10* mutation c.1374-1G>A in a mosaic state. The mutation was not present in DNA extracted from peripheral blood lymphocytes from the father.

DISCUSSION

IWC belongs to the subgroup of keratinopathic ichthyoses within the group of non-syndromic ichthyoses. According to the most recent nomenclature, the disease name should be ichthyosis variegata (2), which is, however, not as descriptive as IWC. The newborn either presents as a collodion baby with a parchment-like membrane covering its body surface or with ichthyosiform erythroderma. Other manifestations are hypoplastic mammillae, ear deformities, hypertrichosis, palmoplantar keratoderma and short stature. The clinical hallmarks are small confetti-like spots of normal skin that develop during early childhood and puberty. The number and size of spots increase over time.

The confetti-like spots of normal skin are previously demonstrated to be caused by reversion of mutations of *KRT10* or *KRT1* by mitotic recombination (9, 10).

The precise diagnosis of the index patient became apparent when she developed islands of normal skin (revertant mosaicism), and was confirmed by genetic testing. Furthermore, the characteristic vacuolar changes of the superficial keratinocytes were identified histologically, when former biopsies were revised (11). The diagnosis was confirmed at the molecular-genetic level, as a previously reported *KRT10* acceptor splice site mutation in intron 6 was demonstrated (9, 12).

The present family is unique, as they present IWC in 2 generations with clinically different phenotypic presentations from the same mutation. The father presented a phenotype resembling naevoid epidermolytic ichthyosis (epidermolytic hyperkeratosis) and the girl presented a clear phenotype of IWC (1, 2, 12). Epidermolytic ichthyosis is also caused by mutations in *KRT10*, although not the keratin tail, which is affected in IWC. Histopathologically, however, the characteristic vacuolar changes in the superficial keratinocytes were similar in the father and the daughter, diagnostic of IWC and ruling out other variants of keratinopathic ichthyoses. Since both the daughter and the father carried the same KRT10 splice site mutation: c.1374-1G>A in intron 6, it was obvious that the father carried the mutation in at least some of his germ cells. The father was a mosaic based on a postzygotic mutation. The identification of a germline mosaicism in the father has implications for the risk of an affected child in future pregnancies, and for the genetic counselling of the family. Prenatal diagnosis can be offered in future pregnancies.

The authors have no conflicts of interest to declare.

REFERENCES

- Guerra L, Diociaiuti A, El Hachem M, Castiglia D, Zambruno G. Ichthyosis with confetti: clinics, molecular genetics and management. Orphanet J Rare Dis 2015; 10: 115.
- Oji V, Tadini G, Akiyama M, Blanchet Bardon C, Bodemer C, et al. Revised nomenclature and classification of inherited ichthyoses: results of the first ichthyosis consensus conference in Sorèze 2009. J Am Acad Dermatol 2010; 63: 607–641.
- Dvorakova V, Watson RM, Terron-Kwiatkowski A, Andrew N, Irvine AD. Congenital reticular ichthyosiform erythroderma. Clin Exp Dermatol 2016; 41: 576–577.
- Lim YH, Choate KA. Expanding the mutation spectrum of ichthyosis with confetti. J Invest Dermatol 2016; 136: 1941–1943.
- Saito R, Boyce A, Hsu CK, Rashidghamat E, Hide M, Wedgeworth EK, et al. Predictive phenotyping of inherited ichthyosis by next-generation DNA sequencing. Br J Dermatol 2017; 176: 249–251.
- Suzuki S, Nomura T, Miyauchi T, Takeda M, Nakamura H, Shinkuma S, et al. Revertant mosaicism in ichthyosis with confetti caused by a frameshift mutation in KRT1. J Invest Dermatol 2016; 136: 2093–2095.
- Takeichi T, Liu L, Abdul-Wahab A, McMillan JR, Stone KL, Akiyama M, et al. Large intragenic KRT1 deletion underlying atypical autosomal dominant keratinopathic ichthyosis. J Invest Dermatol 2016; 136: 2095–2098.
- Pallisgaard G. Incontinentia pigmenti in a newborn boy. Acta Derm Venereol 1969; 49: 197–201.
- 9. Choate KA, Lu Y, Choi M, Zhou J, Elias PM, Farhi A, et al. Mitotic recombination in patients with ichthyosis causes reversion of dominant mutations in KRT10. Science 2010: 330; 94–97.
- Choate KA, Lu Y, Zhou J, Elias PM, Zaidi S, Paller AS, et al. Frequent somatic reversion of KRT1 mutations in ichthyosis with confetti. J Clin Invest 2015; 125: 1703–1707.
- Marghescu S, Anton-Lamprecht I, Rudolph PO, Kaste R. Kongenitale retikuläre ichthyosiforme Erythrodermie. Hautarzt 1984; 35: 522–529.
- Hotz A, Oji V, Bourrat E, Jonca N, Mazereeuw-Hautier J, Betz RC, et al. Expanding the clinical and genetic spectum of KRT1, KRT2 and KRT10 mutations in keratinopathic ichthyosis. Acta Derm Venereol 2016; 96: 473–478.