## Fast-growing Painful Leg Ulcers in a 26-year-old Woman with Systemic Lupus Erythematosus: A Quiz

Julia HARTMANN, Holger A. HAENSSLE, Alexander H. ENK and Ferdinand TOBERER Department of Dermatology, Venereology and Allergology, University Medical Center, Ruprecht-Karls-University, Im Neuenheimer Feld 440, DE-69120 Heidelberg, Germany. E-mail: julia.hartmann@med.uni-heidelberg.de

A 26-year-old woman presented with an 8-month history of a fast-growing, painful ulceration on her right lower leg (Fig. 1). The patient's medical history included systemic lupus erythematosus (SLE), antiphospholipid syndrome, arterial hypertension, hypothyreosis and ovarian cysts. One year previously the patient had had a stroke and Libman-Sacks endocarditis. Her current medication included 100 mg azathioprine, 5 mg prednisone and 150 mg hydroxychloroquine per day, in addition to rivaroxaban.

Initially, the lesion had presented as a painful bluish discoloration with no epidermal involvement and had first been recognized by the patient as a bruise. The patient was referred to the department of surgery. Sonography and a magnetic resonance imaging (MRI) of her right lower leg were performed and the findings were compatible with an organized haematoma. Therefore the lesion was incised and drainage was inserted. Following this procedure a second smaller lesion developed where the drainage had been located. As neither lesion healed the patient was referred to our dermatology outpatient department.

What is your diagnosis? See next page for answer.

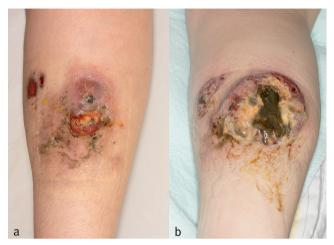

**Fig. 1.** (a) Lower right leg with 2 partially ulcerated lesions measuring approximately 3 cm and 6 cm in diameter. (b) Six weeks later the lesions measured approximately 4 cm and 10 cm in diameter, with a purulent exudate, slightly undermined borders and livid discoloration of the perilesional skin.

# Log Illeore in a 26 year old

### Fast-growing Painful Leg Ulcers in a 26-year-old Woman with Systemic Lupus Erythematosus: A Commentary

Acta Derm Venereol 2019; 99; 250-252.

#### *Diagnosis:* Primary cutaneous CD30<sup>+</sup> anaplastic largecell lymphoma (CD30<sup>+</sup> pcALCL)

A punch biopsy was performed and histopathology showed a dermal oedema, extravasation of red blood cells and an infiltrate consisting of histiocytes, lymphocytes and granulocytes. Furthermore, clusters of large, atypical, hyperchromatic blast-like cells were evident (Fig. 2a,b). The atypical cells showed a strong membranous positivity for CD30 (Fig. 2c) and were negative for anaplastic lymphoma kinase, S-100 protein and AE1/3. Molecular analysis did not show a monoclonal T-cell y-gene rearrangement. A secondary cutaneous involvement by an extracutaneous lymphoma was ruled out by complete haematological staging (including complete blood count, serum protein electrophoresis and peripheral blood immunophenotyping by flow cytometry) and imaging studies (computed tomography of the trunk and abdomen. MRI of the skull. lymph node sonography). No bone marrow biopsy was performed due to its limited value in such cases (1).

In the present case approximately 9 months passed between the initial symptoms and final diagnosis due to the changing clinical presentation. Initially the lesion was diagnosed as a haematoma, as the patient took anticoagulants. In the further course an ulceration developed and a second lesion appeared at the site of surgical intervention, suggestive of a pathergy phenomenon. As the lesions were painful pyoderma gangrenosum (PG) was considered as a differential diagnosis. PG in patients with lupus erythematodes is a well-described phenomenon (2). As the patient was immunosuppressed and the lesion showed a purulent

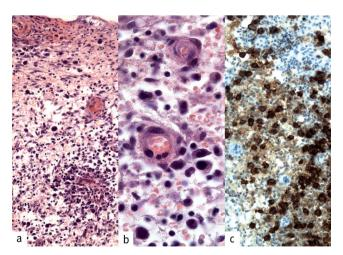

**Fig. 2.** (a, b) Punch biopsy showing an infiltrate consisting of histiocytes, lymphocytes and granulocytes as well as clusters of large, atypical, hyperchromatic blast-like cells (haemtoxylin-eosin, original magnification ×200 and ×630 (oil immersion)). (c) Strong membranous positivity for CD30 (original magnification ×200).

exudate an infectious aetiology also seemed plausible. Nevertheless, microbial swabs and special stains (Giemsa, PAS, Ziehl-Neelson) were inconspicuous. Despite the patient's young age, a malignancy with seeding caused by drainage was considered as a differential. Given a lower cell-to-cell adhesion in cancer cells, iatrogenic interventions, such as drains or fine needle aspiration, might cause cutaneous metastasis, mostly at postoperative drain sites in patients with abdominal or pulmonal malignancies (3, 4). In primary cutaneous CD30<sup>+</sup> anaplastic large-cell lymphoma this phenomenon has not been described previously.

Patients with SLE are at increased risk of developing lymphomas in general (5), and T-cell lymphomas in particular (6). Histopathology in the present case revealed a dense inflammatory infiltrate masking the lymphoma cells; a phenomenon that is seen in pyogenic variants of ALCL (7), whereas in non-pyogenic ALCL lymphoma cells are accompanied by only a small number of reactive cells (8).

CD30<sup>+</sup>pcALCL generally has a favourable prognosis with a 5-year survival rate of >90% and spontaneous resolution in approximately 25% of patients (9, 10), therefore a watchand-wait approach might be reasonable. Nevertheless, in patients with extensive limb disease (multiple lesions on the leg) the 5-year survival rate is much lower, at only 50% (11). In addition, a more rapid progression is seen, as well as significantly lower clinically complete response rates and less durable response (11, 12). The immunosuppressive medication was an additional risk factor in our patient. Several case series have described the poor prognosis of primary cutaneous T-cell lymphomas (including CD30<sup>+</sup>pcALCL) in patients receiving immunosuppressive treatment with varying combinations of azathioprine, cyclosporine and steroids after organ transplantation (13, 14).

The rapid progression and atypical/changing clinical presentation in this case might be explained by the patient's underlying autoimmune disorder and the immunosuppressive medication.

In summary, the present case underlines the need to consider CD30<sup>+</sup>pcALCL as a differential diagnosis in atypical leg ulcers, as well as the importance of clinicopathological correlation, especially in immunosuppressed patients.

#### REFERENCES

- Benner MF, Willemze R. Bone marrow examination has limited value in the staging of patients with an anaplastic large cell lymphoma first presenting in the skin. Retrospective analysis of 107 patients. Br J Dermatol 2008; 159: 1148–1151.
- Gonzalez-Moreno J, Ruiz-Ruigomez M, Callejas Rubio JL, Rios Fernandez R, Ortego Centeno N. Pyoderma gangrenosum and systemic lupus erythematosus: a report of five cases and review of the literature. Lupus 2015; 24: 130–137.
- Di Salvo M, Gambaro G, Pagella S, Manfredda I, Casadio C, Krengli M. Prevention of malignant seeding at drain sites after invasive procedures (surgery and/or thoracoscopy) by hypofractionated radiotherapy in patients with pleural mesothelioma. Acta Oncol 2008; 47: 1094–1098.
- Karayiannakis AJ, Bolanaki H, Tsalikidis C, Simopoulos C. Cutaneous metastasis at a surgical drain site after gastric cancer resection. Case Rep Oncol 2010; 3: 495–497.
- 5. Ponce RA, Gelzleichter T, Haggerty HG, Heidel S, Holdren MS, Lebrec H, et al. Immunomodulation and lymphoma in

humans. J Immunotoxicol 2014; 11: 1-12.

- 6. Anderson LA, Gadalla S, Morton LM, Landgren O, Pfeiffer R, Warren JL, et al. Population-based study of autoimmune conditions and the risk of specific lymphoid malignancies. Int J Cancer 2009; 125: 398-405.
- 7. Burg G, Kempf W, Kazakov DV, Dummer R, Frosch PJ, Lange-Ionescu S, et al. Pyogenic lymphoma of the skin: a peculiar variant of primary cutaneous neutrophil-rich CD30+ anaplastic large-cell lymphoma. Clinicopathological study of four cases and review of the literature. Br J Dermatol 2003; 148: 580-586.
- 8. Kempf W, Kerl K, Mitteldorf C. Cutaneous CD30-positive Tcell lymphoproliferative disorders-clinical and histopathologic features, differential diagnosis, and treatment. Semin Cutan Med Surg 2018; 37: 24-29.
- 9. Wieser I, Tetzlaff MT, Torres Cabala CA, Duvic M. Primary cutaneous CD30(+) lymphoproliferative disorders. J Dtsch Dermatol Ges 2016; 14: 767-782.
- 10. Hees H, Geissler EM, Wolter M, Lamos C, Loser CR, Dippel

E. Pyogenic variant of primary cutaneous CD30+ anaplastic large-cell lymphoma: Spontaneous remission in a young adult. J Dtsch Dermatol Ges 2017; 15: 952-955.

- Woo DK, Jones CR, Vanoli-Storz MN, Kohler S, Reddy S, 11. Advani R, et al. Prognostic factors in primary cutaneous anaplastic large cell lymphoma: characterization of clinical subset with worse outcome. Arch Dermatol 2009; 145: 667-674.
- 12. Lee WJ, Moon IJ, Lee SH, Won CH, Chang SE, Choi JH, et al. Cutaneous anaplastic large-cell lymphoma (ALCL): A comparative clinical feature and survival outcome analysis of 52 cases according to primary tumor site. J Am Acad Dermatol 2016; 74: 1135-1143.
- 13. Ravat FE, Spittle MF, Russell-Jones R. Primary cutaneous Tcell lymphoma occurring after organ transplantation. J Am Acad Dermatol 2006; 54: 668-675.
- 14. Seckin D. Cutaneous lymphoproliferative disorders in organ transplant recipients: update 2014. G Ital Dermatol Venereol 2014; 149: 401-408.