Therapeutic Efficacy of Etretinate on Cutaneous-type Adult T-cell Leukemia-Lymphoma

CLINICAL REPORT

 $Kentaro\ YONEKURA^{1},\ Koichiro\ TAKEDA^{2},\ Nobuyo\ KAWAKAMI^{1},\ Tamotsu\ KANZAKI^{1},\ Takuro\ KANEKURA^{2}\ and\ Atae\ UTSUNOMIYA^{3}$

Departments of ¹Dermatology and ³Hematology, Imamura General Hospital, and ²Department of Dermatology, Kagoshima University Graduate School of Medical and Dental Sciences, Kagoshima Japan

Cutaneous-type adult T-cell leukemia-lymphoma is treated with antiviral or skin-directed therapy. Medications that are used to treat skin lesions of cutaneous T-cell lymphomas are also used for the cutaneous-type adult T-cell leukemia-lymphoma. Etretinate, a synthetic retinoid, has been used for treating cutaneous T-cell lymphomas; however, its clinical effectiveness for the treatment of cutaneous-type adult T-cell leukemia-lymphoma has not been fully studied. We conducted a retrospective assessment of the efficacy and safety of etretinate in 9 patients with cutaneous-type adult T-cell leukemia-lymphoma. Complete and partial responses to etretinate were observed in 1 and 7 patients, respectively. Among the responders, remission was maintained for more than 6 years in 2 patients. These results suggest that etretinate is a promising treatment option for cutaneous-type adult Tcell leukemia-lymphoma.

Key words: adult T-cell leukemia-lymphoma; etretinate; retinoid; cutaneous type.

Accepted Apr 16, 2019; E-published Apr 16, 2019

Acta Derm Venereol 2019; 99: 774-776.

Corr: Kentaro Yonekura, MD, PhD, Department of Dermatology, Imamura General Hospital, 11-23 Kamoikeshinmachi, Kagoshima 890-0064, Japan. E-mail: ke.yonekura@jiaikai.jp

Etretinate, a synthetic retinoid analogue, is widely used for the treatment of cutaneous T-cell lymphomas (CTCLs) as a monotherapy or in combination with other therapies, such as ultraviolet radiation (1, 2). Cutaneous-type adult T-cell leukemia-lymphoma (cATL) is a peculiar subgroup of smoldering-type ATL in which the skin is predominantly affected (3). Patients with cATL are primarily treated with skin-directed therapy, similar to those with CTCLs (2). In Europe and the USA,

SIGNIFICANCE

Cutaneous-type adult T-cell leukemia-lymphoma is a peculiar subgroup of smoldering adult T-cell leukemia-lymphoma associated with cutaneous lesions. Patients with the cutaneous-type adult T-cell leukemia-lymphoma are primarily treated with skin-directed therapy, similar to those with cutaneous T-cell lymphomas. However, once they become resistant to this treatment, the subsequent treatment options are limited. In this original article, we report the results of our retrospective study: etretinate, a synthetic retinoid analogue, which is widely used for the treatment of cutaneous T-cell lymphomas, is highly effective in treating cutaneous-type adult T-cell leukemia-lymphoma.

a combination therapy with interferon (IFN) alpha and azidothymidine (AZT) is available. However, in Japan, it is not yet approved and clinical trials are still underway (4, 5). A few reports have demonstrated the beneficial effects of etretinate in ATL and its off-label use in clinical settings (2, 6, 7). However, its efficacy in ATL has not been systematically evaluated. We demonstrate the clinical efficacy of etretinate in the treatment of cATL in our retrospective study.

METHODS

This study was approved by the human research ethics committee of our hospital and prior written informed consent was obtained from all participants. A total of 9 patients, 8 men and 1 woman, with a median age of 73 years (range 51–80 years), were enrolled into the study. They were treated with etretinate from April 2009 to July 2010. We followed-up these patients until August 2016 in our hospital (**Table I**). Their diagnosis, treatments, laboratory findings and therapeutic results were obtained from their clinical records. Considering that adequate consensus about the definite diagnostic criteria of cATL has not been obtained, in this study, we diagnosed

Table I. Patients characteristics

Case	Age	Sex	Type of eruption	Previous treatment	Combined treatment
1	51	М	Plaque, nodule	Narrow band ultraviolet B	None
2	54	F	Erythema, papule	None	None
3	57	M	Nodule	Narrow band ultraviolet B	Narrow band ultraviolet B
4	68	M	Nodule	Narrow band ultraviolet B	Narrow band ultraviolet B, local electolon beam
5	73	M	Erythema, papule	Psoralen ultraviolet A	PUVA
6	75	M	Nodule	None	None
7	78	M	Erythema, papule	Narrow band ultraviolet B	Narrow band ultraviolet B
8	79	M	Papules	Narrow band ultraviolet B	Narrow band ultraviolet B
9	80	M	Erythema	None	None
Median	73	-		-	-

cATL as the smoldering ATL, associated with cutaneous lesions. The response of cutaneous lesions to etretinate was evaluated by the modified severity weighted assessment tools (mSWAT) before and 3 months after the introduction of the treatment. There are types of ATL eruptions that cannot be assessed with mSWAT, because it was initially designed for assessment of mycosis fungoides and Sezary syndrome. We treated papules as plagues and nodules as tumors, considering the spread of the lesions vertically. Response to the treatment was recorded according to the modified response criteria for ATL (4). The long-term response of cutaneous lesions was evaluated by the physician's global assessment (PGA), in which erythema, induration, papules, and nodules were taken into consideration. The severity of adverse reactions was evaluated according to the National Cancer Institute Common Terminology Criteria for Adverse Events (NCI-CTCAE), version 3.0. Paired t-test was used for comparing the mSWAT scores before and after treatment. Progression-free survival (PFS) was defined as the time ranging from the start of etretinate treatment to disease progression. PFS was estimated using the Kaplan–Meier method. Statistical analysis was performed using Graphpad Prism 5 (Graphpad Software, La Jolla, CA, USA) and p-values < 0.05 indicated statistical significance.

RESULTS

Before etretinate treatment, 6 patients received ultraviolet radiation, which was continued in 5 patients after the etretinate initiation. In one patient, local electron beam irradiation was carried out on a tumor lesion, which was excluded from the mSWAT evaluation (Table I). Treatment and observation periods were 3 to > 77 months (median > 16) and 8 to > 77 months (median > 24), respectively. The median mSWAT scores decreased significantly from 28 (ranging from 0.2 to 102.1) before treatment to 5.8 (ranging from 0 to 72) 3 months after the commencement of etretinate (**Table II**, **Fig. 1**; p=0.0296, paired *t*-test,). The mSWAT score improved by more than 50% in 8 patients; after the 3-month treatment, complete response (CR) and partial response (PR) were seen in 1 and 7 patients, respectively (Table II). In the 8 responders. etretinate was discontinued due to disease progression in 2 patients and adverse events in 1 patient. Etretinate treatment was continued in the other 5 patients. CR and PR were maintained in 1 patient, each for more than 6 years, as evaluated by PGA (Table III). Median observa-

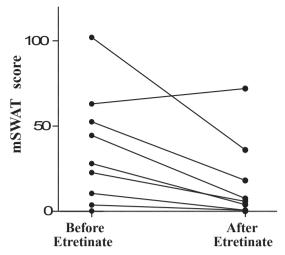

Fig. 1. Modified severity weighted assessment tools (SWAT) score before and after 3 months treatment with etretinate. Modified SWAT scores are significantly improved after 3 months of etretinate treatment (p = 0.0296, paired t-test).

tion period was 16 months (range 8 to 77 months) and median PFS was 25 months (**Fig. 2**).

Adverse events were observed in all patients. Grade 2 cheilitis was seen in all 9 patients and was successfully controlled by the application of a moisturizer or a topical steroid. Grade 3 paronychia developed in 4 patients and was treated with a topical steroid. Etretinate was discontinued because of a grade 2 lower back pain in one patient.

DISCUSSION

Retinoids are structural and functional derivatives of vitamin A. Because they act as biological response modifiers, they are often used in cancer treatment. Retinoids bind to 2 kinds of receptors: retinoic acid receptors (RARs) and retinoid X receptors (RXRs). These are distinct families of nuclear receptors that regulate gene transcription. Each receptor comprises of 3 subtypes, α , β , and γ , which bind to specific ligands. Etretinate binds to RARs and promotes the transcription of genes, which regulate the terminal differentiation of malignant cells (8).

Table II. Clinical effect and laboratory data before and after etretinate treatment

Case	Before				After 3 months				Clinical response
	Abn-ly (%)	LDH (U/dl)	sIL-2R (IU/I)	mSWAT score	Abn-ly (%)	LDH (U/dl)	sIL-2R (IU/I)	mSWAT score	by mSWAT score
1	0	191	659	22.8	0	205	434	5.8	Partial response
2	0.5	235	1,215	44.5	0	251	611	7.5	Partial response
3	0	260	1,982	63	0	220	2,076	72	Stable disease
4	2.5	157	717	10.5	2.5	187	676	0.6	Partial response
5	1	199	2,236	52.6	0.2	231	1,217	18.15	Partial response
6	0.5	156	427	3.8	0.5	210	1,174	0.6	Partial response
7	7	307	1,880	28	9	310	3,205	3.9	Partial response
8	1.5	286	2,180	102.1	1	206	1,492	36.05	Partial response
9	3	137	587	0.2	1	176	707	0	Complete response
Median	1.0	199	1,215	28	0.5	210	1,174	5.8	

Abn-ly: abnormal lymphocyte count in peripheral blood; LDH: lactate dehydrogenase; sIL-2R: soluble interleukin-2 receptor.

Table III. Long-term response

Case	Best response	Treatment period (months)	Reason of discontinuation	Cause of death	Overall survival (months)
1	Partial response	25	Adverse event (low back pain)	Pulmonary embolism	44
2	Complete response	77+	Continue: partial response		77+
3	Stable disease	3	Progressive disease	Adult T-cell leukemia-lymphoma	13
4	Partial response	75+	Continue: partial response		75+
5	Partial response	16+	Continue: partial response		16+
6	Complete response	15	Progressive disease	Adult T-cell leukemia-lymphoma	31
7	Partial response	15	Progressive disease	Adult T-cell leukemia-lymphoma	22
8	Partial response	8+	Continue: partial response		8+
9	Complete response	24+	Continue: complete response		24+

Patients with cATL require effective treatment because their quality of life (QoL) is impaired due to the visible cutaneous lesions. Treatments for CTCL have been applied for cATL due to their clinical and pathological similarities. Patients with cATL are managed with watchful waiting, antiviral therapy, using drugs such as AZT and IFN, skin-directed therapy such as ultraviolet radiation, local radiation with an electron beam, oral retinoid, or single-agent chemotherapy, using methotrexate, etoposide, or sobuzoxane (2). The use of antiviral agents in Japan is limited to clinical trials so far. A few clinical trials that used retinoids to treat ATL have recently been reported. Inozume et al. reported a case of cATL that was treated with etretinate. In this case, etretinate was started at a daily dose of 60 mg. The dose was gradually decreased and discontinued 34 months after achieving remission, which lasted 47 months (6). Senba-Nakata et al. reported a case of lymphoma-type ATL that progressed from a cutaneous-type ATL in an elder patient. They used etretinate, at a daily dose of 30–40 mg, in combination with 20 mg/day prednisolone, and observed a good response. This patient's ATL was controlled well for one year (7). In a case series study, another synthetic retinoid, all-trans retinoic acid (ATRA), was administered to 6 patients with smoldering-type ATL that predominantly affected the skin. Two of the patients obtained PR without serious adverse events (9).

In the present study, etretinate was administered at a daily dose of 10–40 mg to 9 cATL patients. A high re-

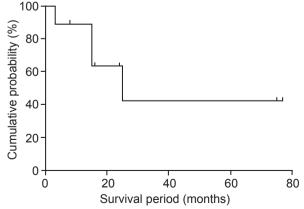

Fig. 2. Progression-free survival (PFS) after treatment with etretinate. Median PFS was 25 months.

sponse rate was observed, as evidenced by the mSWAT scores and the modified response criteria for ATL, and remission was obtained in 8 patients. As this was a retrospective study with the limitations of the lack of controls, there may be biases owing to the compliance or case selection. However, these results reveal that etretinate is highly effective in treating cATL, as a monotherapy or in combination with phototherapy. We propose that oral retinoids are a safe treatment option for cATL patients. It improves their QoL by relieving the skin symptoms. To evaluate, whether etretinate contributes to an improved prognosis for cATL patients, further studies with a larger sample population are needed.

The authors have no conflicts of interest to declare.

REFERENCES

- Claudy AL, Rouchouse B, Boucheron S, Le Petit JC. Treatment of cutaneous lymphoma with etretinate. Br J Dermatol 1983: 109: 49–56.
- Sugaya M, Hamada T, Kawai K, Yonekura K, Ohtsuka M, Shimauchi T, et al. Guidelines for the management of cutaneous lymphomas (2011): a consensus statement by the Japanese Skin Cancer Society Lymphoma Study Group. J Dermatol 2013: 40: 2–14.
- Yonekura K, Utsunomiya A, Seto M, Takatsuka Y, Takeuchi S, Tokunaga M, et al. Human T-lymphotropic virus type I proviral loads in patients with adult T-cell leukemia-lymphoma: Comparison between cutaneous type and other subtypes. J Dermatol 2015; 42: 1143–1148.
- Tsukasaki K, Hermine O, Bazarbachi A, Ratner L, Ramos JC, Harrington W Jr, et al. Definition, prognostic factors, treatment, and response criteria of adult T-cell leukemialymphoma: a proposal from an international consensus meeting. J Clin Oncol 2009; 27: 453–459.
- Utsunomiya A, Choi I, Chihara D, Seto M. Recent advances in the treatment of adult T-cell leukemia-lymphomas. Cancer Sci 2015; 106: 344–351.
- Inozume T, Matsue H, Furuhashi M, Nakamura Y, Mitsui H, Ando N, et al. Successful use of etretinate for long-term management of a patient with cutaneous-type adult T-cell leukaemia/lymphoma. Br J Dermatol 2005; 153: 1239–1241.
- Senba-Nakata K, Hatano Y, Ishikawa K, Ishikawa T, Otani Y, Takeuchi Y, et al. Etretinate combined with low-dose prednisolone for an aged patient with adult T-cell leukaemia/ lymphoma. Clin Exp Dermatol 2010; 35: e153-154.
- Huen AO, Kim EJ. The role of systemic retinoids in the treatment of cutaneous t-cell lymphoma. Dermatol Clin 2015; 33: 715-729.
- Maeda Y, Yamaguchi T, Hijikata Y, Tanaka M, Hirase C, Takai S, et al. Clinical efficacy of all-trans retinoic acid for treating adult T cell leukemia. J Cancer Res Clin Oncol 2008; 134: 673–677.