Supplementary material to article by Y. Qi et al. "Acrodermatitis Continua of Hallopeau with Granuloma-like Vegetation, Osteolysis and IL36RN Mutation"

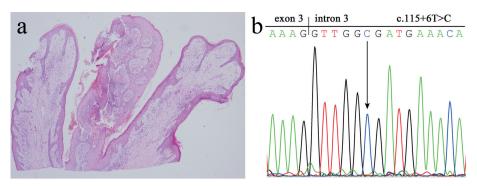

Fig. S2. (a) Histopathology showed irregular epidermal hyperplasia, diffuse dermal infiltrates comprised primarily of neutrophils and dilated small vessels filled with neutrophils (haematoxylin and eosin stain, original magnification ×40). (b) Homozygous mutation, c.115+6T>C in the *IL36RN* gene.

Acta Derm Venereol 97, 2017