

DPP4i (Linagliptin→Alogliptin for 2years)

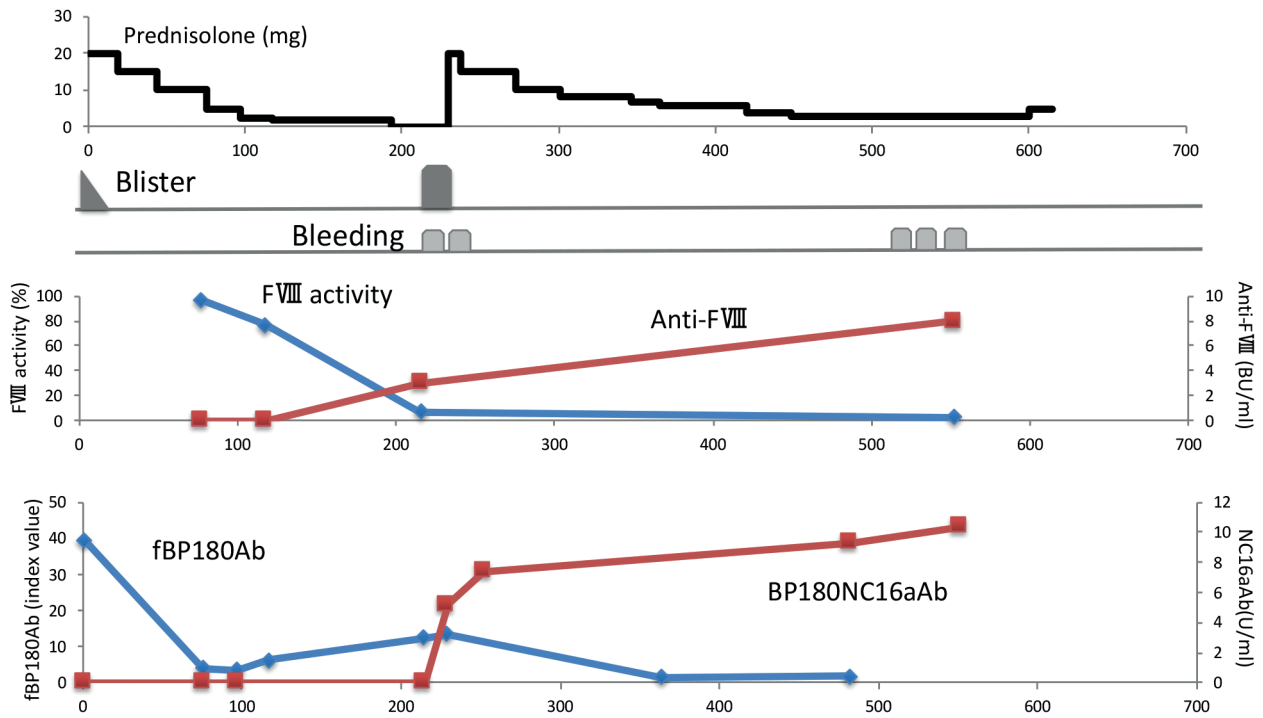

Fig. S1. Clinical symptoms and laboratory findings in current case after onset of bullous pemphigoid in relation to treatment.