

Immunoblot analysis

Rat bladder IIF	+	+
Envoplakin	-	+
Periplakin	+?	+
Desmoglein 1	-	-
Desmoglein 3	-	-

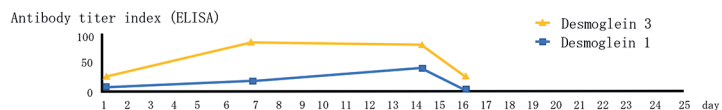

Fig. S1. Clinical course and changes in blotting.