Supplementary material to article by F. Maqsood et al. "Eruptive Pseudoangiomatosis: Clinicopathological Report of 20 Adult Cases and a Possible Novel Association with Parvovirus B19"

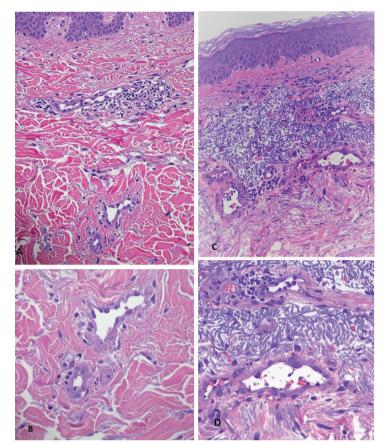

Fig. S1. (A) Biopsy sample shows dilated blood vessels in the upper dermis with mild perivascular mononuclear infiltrate. There is no blood vessel proliferation. Haematoxylin-eosin stain (H&E) (original magnification ×10). (B) Prominent plump endothelial cells are evident. H&E stain (original magnification ×40). (C) Some red blood extravasation can be seen, as well as intravascular neutrophils. H&E (original magnification ×20). (D) Dilated blood vessels with intravascular neutrophils. H&E stain (original magnification ×40).