Supplementary material to article by A. Kreuter et al. "Lupus-like skin Eruptions as Indicator of Disease Progression and Poor Outcome in Patients with Haematological Malignancies"

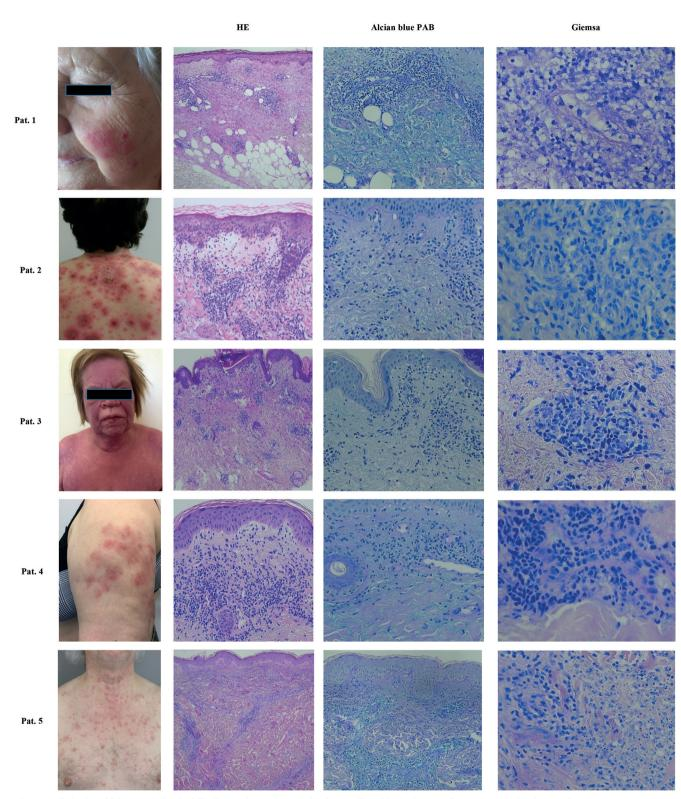

Fig. S1. Clinical and histopathological findings of 5 patients with lupus-like skin lesions at first presentation in our department. The clinical characteristics (type of lupus and location of skin lesions) and histopathology (inflammatory infiltrates, mucin deposition, and presence of atypical blasts) are detailed in Table I. HE: haematoxylin and eosin, original magnification ×40. Alcian blue PAS (periodic acid-Schiff), original magnification ×100. Giemsa, original magnification ×400.

ActaDV