SHORT COMMUNICATION

Pemphigoid Nodularis with Diverse IgG, IgA and IgE Antibodies Showing Neutrophilic Papillary Microabscesses

Akihiko Asahina¹, Atsuko Niizuma¹, Ayaka Ohzono², Norito Ishii², Hiroshi Koga² and Takashi Hashimoto²

Departments of Dermatology, ¹National Hospital Organization Sagamihara National Hospital, 18-1 Sakuradai, Minami-ku, Sagamihara, Kanagawa 252-0392, and ²Kurume University School of Medicine, and Kurume University Institute of Cutaneous Cell Biology, Kurume, Japan. E-mail: asahina-tky@umin.ac.jp Accepted May 20, 2014, Epub ahead of print May 23, 2014

Pemphigoid nodularis is a variant of bullous pemphigoid (BP) with the clinical manifestation of prurigo nodularis, and it may lack clinical blistering (1). We present a case of this entity showing papillary neutrophilic microabscesses histopathologically, together with a diverse set of IgG, IgA, and IgE autoantibodies in the sera.

CASE REPORT

A 47-year-old Japanese woman presented with severely pruritic lesions which had persisted for 7 months. Excoriated and crusted nodules were distributed on the trunk and extremities. Small tense blisters and erosions were also observed, and the upper palate was involved (Fig. 1a,b). Laboratory examinations revealed eosinophilia (11.5%: 1,232/mm³) and increased levels of serum CRP (3.24 mg/dl; normal: 0-0.4 mg/dl) and IgE (15,700 IU/ml; normal: 0-250 IU/ml). A biopsy specimen of a nodule showed hyperkeratosis, acanthosis, and perivascular infiltration with subepidermal cleft formation. The papillary dermis showed accumulation of neutrophils with some eosinophils (Fig. 1c). Another biopsy from a blister confirmed its subepidermal localisation, and inflammatory cells included more eosinophils than neutrophils (Fig. 1d). Direct immunofluorescence (DIF) revealed linear basement membrane zone (BMZ) deposits of IgG, IgA and C3, while neither IgM nor IgE was deposited (Fig. S1a,b¹). Indirect immunofluorescence (IIF) showed IgG anti-BMZ antibodies, and the presence of IgA anti-BMZ antibodies was also detected weakly. On IIF of 1M

NaCl-split-skin sections, both IgG and IgA antibodies bound to the epidermal side (Fig. S1c,d1), however, IIF failed to detect IgE anti-BMZ antibodies. Enzyme-linked immunosorbent assays (ELISAs) revealed circulating IgG antibodies to the BP180 NC16a domain (index 108.67; normal < 9) and the N- and C-terminal domains of BP230 (index 101.04; normal <9). ELISAs also revealed IgA antibodies to BP230 (optical density (OD) 0.256; normal < 0.15), but not to BP180 (OD 0.07; normal < 0.15). By novel ELISAs using the same recombinant proteins (Ohzono A et al., unpublished data), IgE antibodies reacted with both BP180 (OD 1.37; normal < 0.141) and BP230 (OD 2.044; normal < 0.021). Immunoblotting of normal human epidermal and dermal extracts revealed IgG antibodies to the 190 kDa periplakin, without other reactivities of IgG, IgA and IgE antibodies. However, immunoblotting detected IgG, but not IgA or IgE, antibodies reactive with the BP180 NC16a domain (Fig. S2a¹), with no reactivity to the BP180 C-terminal (BP915) domain (Fig. S2b1). By using concentrated culture supernatant of HaCaT cells, IgG, but not IgA or IgE, antibodies to the 120 kDa LAD-1 were detected (Fig. S2c1).

The patient had rheumatoid arthritis (anti-CCP antibody: 12.3; normal: 0–4.4 U/ml), but it was under good control with auranofin and etodolac, and there was no history of taking penicillamine or bucillamine that might induce autoimmune blistering diseases. Under the diagnosis of pemphigoid nodularis, systemic prednisolone 40 mg (1 mg/kg)/day started, together with minocycline and nicotinic acid. Although she responded well to therapy, some blisters recurred afterwards. Subsequently, with prednisolone 7.5 mg/day and cyclosporine 50 mg/day, pruritic nodules were still persistent, but bullous lesions were no longer observed.

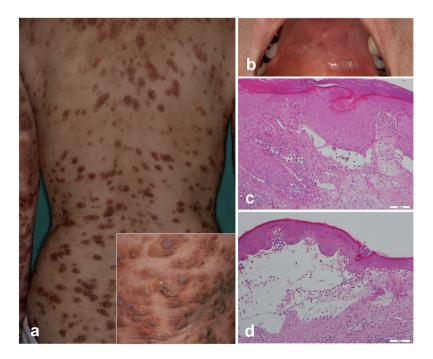

DISCUSSION

Considering that DIF and IIF showed IgA anti-BMZ antibodies, our patient can be diagnosed with linear IgA/IgG bullous dermatosis (LAGBD), or a variant of linear IgA bullous dermatosis (LABD) (2). Interestingly, immunoblotting analysis, IgG, but not IgA, antibodies was shown to react with LAD-1, the shedded

Fig. 1. Clinical manifestations and histopathological findings. Elevated pruritic nodules on the back studded with excoriations and occasional crusts. Insert shows small tense blisters on the right arm (a). Erosion on the upper palate (b). Biopsy specimen of a pruriginous nodule on the right lower arm showing subepidermal cleft formation and papillary neutrophilic microabscesses (c), and an adjacent blister showing its subepidermal localisation with inflammatory cells consisting of more eosinophils than neutrophils (d) (Haematoxylin-eosin stain; original magnifications \times 200).

© 2015 The Authors. doi: 10.2340/00015555-1900 Journal Compilation © 2015 Acta Dermato-Venereologica. ISSN 0001-5555

ectodomain of BP180. While it is possible that IgG antibodies simply recognised the overlapping portion of the NC16a domain and the LAD-1 molecule (3), one can consider the possibility of development of IgG antibodies to multiple epitopes. In BP, intra- and intermolecular epitope spreading occurs relatively frequently, probably as a result of the inflammatory cascade and tissue damage caused by autoimmunity to an initial epitope (3). Intense scratching of pruritic nodules may have released and exposed BP180 and its shedded form to immunocompetent cells, and brought about this particular epitope spreading. The contribution of IgG antibodies against LAD-1 remains speculative, but in mucous membrane pemphigoid, patients with the dual IgG reactivity to full-length BP180 and LAD-1 exhibited most severity (4).

As for IgA antibodies, ELISA showed their reactivity with BP230, but not BP180. This is in agreement with a previous ELISA study revealing the presence of IgA reactivity with BP180 and/or BP230 in BP sera (5). Repeated scratching apparently facilitated autoimmunity against intracellular BP230 and class-switching from IgG to IgA. Our patient had an oral mucosal lesion, and this finding may be supported by circumstantial evidence for a relationship between IgA autoantibodies and the presence of mucosal inflammation (4). In addition, there are cases of LABD showing the clinical picture of prurigo nodularis, suggesting that IgA antibodies themselves may cause pruriginous lesions. However, IgA typically targeted LAD-1 in those cases (6, 7), and IgA anti-BP230 antibodies could be non-pathogenic.

The presence of neutrophilic microabscesses herein suggests that IgA antibodies may recruit neutrophils by cross-linking IgA FcR (Fc α RI). Indeed, serum IgA autoantibodies from patients with LABD recruited and activated human granulocytes, mostly neutrophils, at the dermo-epidermal junction in cryosections of human skin (8). There is a report of an atypical case of LABD with IgA anti-BP230 antibodies, who showed non-bullous, subacute prurigo-like eruptions with neutrophilic microabscesses without dermo-epidermal separation (9).

Finally, our patient had IgE antibodies against BP180 NC16a domain and BP230. These antibodies may be present in BP sera, and IgE anti-BP180 antibodies are related to the activity of BP (10). The lack of IgE staining at the BMZ by DIF and IIF was also documented previously (11). Aside from some technical issues, IgE anti-BP180 may preferentially act by binding to high affinity FccRI; IgE autoantibodies cause activation and degranulation of mast cells, basophils and eosinophils via FccRI, leading to release of histamine, proteases and other inflammatory mediators. This possibility was strengthened in a model using human skin grafted onto nude mice injected intradermally with BP IgE (12).

Intense pruritus in our patient may be a result of such mechanism, forming a vicious itch-scratch cycle.

In conclusion, pemphigoid nodularis may present with numerous autoantibodies, speculatively because of intense scratching of pruritic nodules followed by the release and exposure of multiple antigens. The comorbidity of our patient, i.e. rheumatoid arthritis, also implies predisposition to autoimmunity. Neutrophil infiltration may be linked to the presence of IgA autoantibodies. To address these hypotheses, immunological profiles of pemphigoid nodularis warrant further investigation, as well as the roles of IgA and IgE antibodies.

The authors declare no conflict of interest.

REFERENCES

- 1. Powell AM, Albert S, Gratian MJ, Bittencourt R, Bhogal BS, Black MM. Pemphigoid nodularis (non-bullous): a clinicopathological study of five cases. Br J Dermatol 2002; 147: 343–349.
- Shimizu S, Natsuga K, Shinkuma S, Yasui C, Tsuchiya K, Shimizu H. Localized linear IgA/IgG bullous dermatosis. Acta Derm Venereol 2010; 90: 621–624.
- Di Zenzo G, Thoma-Uszynski S, Calabresi V, Fontao L, Hofmann SC, Lacour JP, et al. Demonstration of epitope-spreading phenomena in bullous pemphigoid: results of a prospective multicenter study. J Invest Dermatol 2011; 131: 2271–2280.
- Oyama N, Setterfield JF, Powell AM, Sakuma-Oyama Y, Albert S, Bhogal BS, et al. Bullous pemphigoid antigen II (BP180) and its soluble extracellular domains are major autoantigens in mucous membrane pemphigoid: the pathogenic relevance to HLA class II alleles and disease severity. Br J Dermatol 2006; 154: 90–98.
- 5. Horvath B, Niedermeier A, Podstawa E, Muller R, Hunzelmann N, Karpati S, et al. IgA autoantibodies in the pemphigoids and linear IgA bullous dermatosis. Exp Dermatol 2010; 19: 648–653.
- Maruta Y, Ohata C, Ishii N, Koga H, Ohyama B, Dainichi T, et al. Linear IgA bullous dermatosis with a prurigo nodularislike appearance. Eur J Dermatol 2013; 23: 107–109.
- Torchia D, Caproni M, Del Bianco E, Cozzani E, Ketabchi S, Fabbri P. Linear IgA disease presenting as prurigo nodularis. Br J Dermatol 2006; 155: 479–480.
- van der Steen LP, Bakema JE, Sesarman A, Florea F, Tuk CW, Kirtschig G, et al. Blocking Fcα receptor I on granulocytes prevents tissue damage induced by IgA autoantibodies. J Immunol 2012; 189: 1594–1601.
- Torchia D, Caproni M, Cozzani E, Ketabchi S, Fabbri P. Subacute prurigo-like linear IgA disease. Int J Dermatol 2007; 46: 1101–1103.
- Iwata Y, Komura K, Kodera M, Usuda T, Yokoyama Y, Hara T, et al. Correlation of IgE autoantibody to BP180 with a severe form of bullous pemphigoid. Arch Dermatol 2008; 144: 41–48.
- Dimson OG, Giudice GJ, Fu CL, Van den Bergh F, Warren SJ, Janson MM, et al. Identification of a potential effector function for IgE autoantibodies in the organ-specific autoimmune disease bullous pemphigoid. J Invest Dermatol 2003; 120: 784–788.
- Fairley JA, Burnett CT, Fu CL, Larson DL, Fleming MG, Giudice GJ. A pathogenic role for IgE in autoimmunity: bullous pemphigoid IgE reproduces the early phase of lesion development in human skin grafted to nu/nu mice. J Invest Dermatol 2007; 127: 2605–2611.

¹https://doi.org/10.2340/00015555-1900