SHORT COMMUNICATION

Cutaneous Leishmaniasis Mimicking A Pyogenic Granuloma

Sara Alcántara Luna¹, Francisco Peral Rubio¹, Manuel Perea Cejudo¹, Juan José Ríos Martín², Lara Ferrándiz Pulido¹ and Francisco Camacho-Martinez¹

¹Dermatology, and ²Pathology, Units. Hospital Virgen Macarena, ES-41073 Sevilla, Spain. E-mail: alcantaralunasara@gmail.com Accepted Jun 9, 2014; Epub ahead of print Jun 10, 2014

The *Leishmania* genus is formed by parasitic protozoa which are transmitted by the bite of infected female sand flies. Cases of sexual, vertical or transfusional transmission or via infected needles have also been described. In humans, 4 forms of this disease have been described: localised cutaneous (LC), diffuse cutaneous, mucocutaneous and visceral (1). LC counts for 50-75% of all cases (2), it is the mildest form of the disease and can be caused by any species of Leishmania. In Spain, the most frequent form is the oriental sore caused by L. infantum (2). Most cases resolve spontaneously within one year. In United States and Europe, the incidence is increasing due to tourism and co-infection with HIV. The morphological spectrum of LC is very wide; the most characteristic presentation is the nodular ulcerative lesion, characterised by painless crater-like ulcers with a necrotic base and covered by an adhesive crust. The main complication of LC is its progression in some strains towards the other 3 forms of the disease (3). In patients with AIDS and other diseases associated with immunosuppression the risk of dissemination is much higher than in the immunocompetent. We present a case of LC with clinical and histopathological features similar to a pyogenic granuloma.

CASE REPORT

A 43-year-old man, former drug-user by injection, co-infected with hepatitis C virus and HIV (stage C3), who had begun antiretroviral therapy treatment 2 weeks before visit to our clinic. The patient was consulted due to an exophytic lesion with a 3-month progression, located on the internal lateral side of the thumb of the right hand, after infection probably from a sand fly in Seville, Spain. On clinical examination, it presented a soft red wine-coloured nodular element, 2 cm in diameter and a central haemorrhagic scab (no photos taken). Clinical diagnosis was pyogenic granuloma, thus proceeding to excision by shaving and electrocoagulation. Histopathological study showed vascular proliferation covered by hyperplastic epidermis with peripheral collarettes similar to those seen in pyogenic granuloma. Dermal stroma was oedematous with areas of lymphoplasmacytic inflammatory infiltrate and numerous histiocytes containing intracytoplasmatic microorganisms identified as L. amastigotes (Fig. 1). The absence of symptoms and signs suspicious of systemic disease led to the diagnosis of LC with an angiomatoid pattern. At present, 6 months after complete excision, the lesion has not recurred.

DISCUSSION

Morphologically, different types of LC have been described: zosteriform, erysipeloid, lupoid, sporotrichoid,

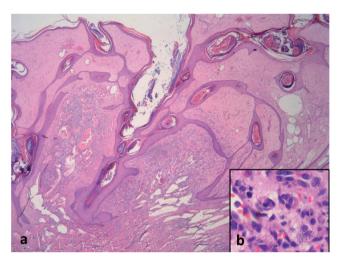

Fig. 1. Pyogenic granuloma-like reactive vascular lesion, formed by a vascular proliferation covered by hyperplasic epidermis with collarettes (a). Lymphohistocytic inflammatory infiltrates with plasma cells (b).

eczematoid, psoriasiform, chancreform, annular, keloidlike or warty (4, 5), suggesting an inflammatory or tumoural aetiology (6). This morphological variability has been related to the humoral and/or cellular immune response of the host and to the type of Leishmania involved (7). Histopathology of the initial lesions of LC usually shows a dermal inflammatory infiltrate, dense and diffuse, formed by histiocytes, lymphocytes and plasma cells. The most effective diagnostic test is identification of amastigotes in the histiocyte cytoplasm (also known as Leishman-Donovan bodies) or in the extracellular space after vacuolar rupture. PCR is a decisive and accurate diagnostic technique despite the fact that it is difficult to perform and its success depends on the stage of the disease (7). As the lesion progresses, the number of amastigotes per microscopic field decreases and histological features are more similar to chronic LC, predominating a granulomatous tuberculoid pattern without nodular/diffuse necrosis (8). In 1980, Ridley (9) proposed 5 different groups by histological response: (i) histologically normal skin with areas of collagen degeneration, (ii) dermal necrotizing process, (iii) diffuse dermal inflammatory infiltrate, (iv) scarce Langerhans' giant cells and epithelioid histiocytes and (v) properly formed epithelioid granulomas. However, there are many publications of cases which do not fit neatly with any of these groups. Atypical forms of presentation usually show a marked epidermal hyperplasia simulating different diseases such as squamous cell carcinoma (10), deep fungal infection or secondary syphilis; granulomatous (sarcoidal and elastolytic) simulating lupoid rosacea or granuloma annulare (11); there are even cases showing overall necrosis. In a series of 57 cases of LC, confirmed by PCR, published in 2012 by Saab et al. (7), other forms such as panniculitis (12), tuberculosis-like lesions, mycosis, anaplastic T-cell lymphoma, sarcoidosis, pityriasis lichenoides, indeterminate leprosy, subacute spongiotic dermatitis or lichen planus are described. However, we have not found any case of LC with an angiomatoid pattern in the reviewed publications.

The most frequently described clinical presentation of leishmaniasis in patients coinfected with HIV is visceral. These patients present with 2 main types of cutaneous lesions: those specifically produced by Leishmania, usally papulo-nodular and simulating multiple dermatofibromas (13) or Kaposi sarcomas (14), and those in which the presence of the parasite is incidental such as Kaposi sarcomas, bacillary angiomatosis, herpes zoster and simplex. In this sense, cutaneous detection of Leishmania is frequent in HIV-infected individuals with visceral leishmaniasis. Sometimes Leishmania is associated with changes attributable to other dermatological processes, and its presence does not imply a causative role (15). It is also possible to isolate parasites from healthy skin of co-infected subjects. In the case described above, there was no evidence of visceral involvement due to the absence of systemic signs or symptoms. Although the histological background of LC was not characteristic of Kaposi's sarcoma, immunohistochemistry was negative for herpes virus type 8. In patients with combined HIV and LC, neither specific nor characteristic lesions were described, although there is a higher risk of atypical presentation, with mucocutaneous and visceral dissemination as well as numerous recurrences after treatment.

Arrais-Silva et al. (16) proved by immunohistochemistry the presence of type $I\alpha$ hypoxia-induced factor in tissue infected by L. amazonensis. This is a protein with angiogenic properties, which is synthesised by tissue macrophages in hypoxic conditions. Although we have not been able to prove its presence in this study, it would be a causal hypothesis of the observed angiogenic pattern. In the Arrais-Silva study, the presence of type $I\alpha$ hypoxia-induced factor was in tissue infected by L. Amazonensis and due to the most common species in Spain is L. Infantum, we cannot extrapolate these findings.

REFERENCES

 Ghosn SH, Kurban AK. [Leishmaniasis and other protozoan infections. In: Infestations, bites and stings.] In: Gilchrest BA, Katz SE, Goldsmith LA, Wolff K, Katz SI, Paller AS, et al. Fitzpatrick. Dermatology in General Medicine. 7th ed. Buenos Aires: Panamerican Medical 2009, p. 2001–2007 (in Spanish).

- Kohler S. Muscle, adipose and cartilage neoplasms. In: Neoplasms of the skin. In: Mascaró Galy JM, Bolognia JL. Dermatology. 2° ed. Spain: Elsevier, 2008; p. 1833–1835.
- 3. Daneshbod Y, Oryan A, Davarrmanesh M, Shirian S, Negahban S, Aledavood A, et al. Clinical, histopathologic, and cytologic diagnosis of mucosal leishmaniasis and literature review. Arch Pathol Lab Med 2011; 135: 478–482.
- 4. Abdull Gaffar B, Almualla A. An unidentified ulcer on the dorsum of the hand. Int J Dermatol 2011; 50: 667–669.
- 5. Mejía DE, Restrepo R, Toro AM. [Verrucous mucocutaneous leishmaniasis: an unfrequent variant disease.] Rev Asoc Col Dermatol 2008; 16: 97–99 (in Spanish).
- Karamian M, Motazedian MH, Fakhar M, Pakshir K, Jowkar F, Rezanezhad H. Atypical presentation of Old-World cutaneous leishmaniasis, diagnosis and species identification by PCR. J Eur Acad Dermatol Venereol 2008; 22: 958.
- 7. Saab J, Fedda F, Khattab R, Yahya L, Loya A, Satti M, et al. Cutaneous leishmaniasis mimicking inflammatory and neoplastic processes: a clinical, histopathological and molecular study of 57 cases. J Cutan Pathol 2012; 39: 251–262.
- 8. Martín-Ezquerra G, Fisa R, Riera C, Rocamora V, Fernández-Casado A, Barranco C, et al. Role of Leishmania spp. Infestation in nondiagnostic cutaneous granulomatous lesions: report of a series of patients from a Western Mediterranean area. Br J Dermatol 2009; 161: 320–325.
- Ridley DS. A histological classification of cutaneous leishmaniasis and its geographical expression. Trans R Soc Trop Med Hyg 1980; 74: 515–521.
- Quintella LP, Cuzzi T, de Fátima Madeira M, Valete-Rosalino CM, de Matos Salgueiro M, de Camargo Ferreira e Vasconcellos E, et al. Cutaneous leishmaniasis with pseudoepitheliomatous hyperplasia simulating squamous cell carcinoma. Am J Dermatopathol 2011; 33: 642–644.
- Böer A, Blödorn-Schlicht N, Wiebels D, Steinkraus V, Falk TM. Unusual histopathological features of cutaneous leishmaniasis identified by polymerase chain reaction specific for Leishmania on paraffin embedded skin biopsies. Br J Dermatol 2006; 155; 815–819.
- Eryilmaz A, Durdu M, Baba M, Bal N, Yigit F. A case with two unusual findings: cutaneous leishmaniasis presenting as panniculitis and pericarditis after antimony therapy. Int J Dermatol 2010; 49: 295–297.
- Forsyth SF, Lawn SD, Miller RF, Fernando JJR, Lockwood DNJ, Vega-Lopez F. Multiple dermatofibroma-like lesions in a human immunodeficiency virus-positive patient coinfected with visceral leishmaniasis. Br J Dermatol 2003; 148: 185–187.
- Hinojosa MC, González MI, Martínez G, Santiago AG. [Leishmanial parasitation of Kaposi's sarcoma in a HIV patient.] Rev Esp Quimioter 2011; 24: 54–55 (in Spanish).
- Bosch RJ, Rodrigo AB, Sánchez P, Gálvez MV, Herrera E. Presence of Leishmania organisms in specific and nonspecific skin lesions in HIV-infected individuals with visceral leishmaniasis. Int J Dermatol 2002; 41: 670–675.
- Arrais-Silva WW, Paffaro VA, Yamada AT, Giorgio S. Expression of hypoxia-inducible factor-1α in the cutaneous lesions of BALB/c mice infected with Leishmania amazonensis. Exp Molec Pathol 2005; 78: 49–54.
- 17. Hayani K, Dandashli A, Weisshaar E. Cutaneous Leishmaniasis in Syria: clinical features, current status and the effects of war. Acta Derm Venereol 2015; 95: 62–66¹.
- Fawcett JM, Hay RJ. Cutaneous Leishmaniasis and human conflict. Acta Derm Venereol 2015; 95: 3–4¹.

¹Note added in proof: During the final processing of this paper two related papers have recently been published (17, 18).