### SHORT COMMUNICATION

## Tick Attachment Cement with a Feeding Cavity in the Deep Dermis of the Penis

Kazunori Okahashi<sup>1</sup>, Naoki Oiso<sup>1</sup>, Yasuhiro Yano<sup>2</sup> and Akira Kawada<sup>1</sup>

<sup>1</sup>Department of Dermatology, Kinki University Faculty of Medicine, 377-2 Ohno-Higashi, Osaka-Sayama, Osaka 589-8511, and <sup>2</sup>Department of Pathological Sciences, Faculty of Medical Sciences, University of Fukui, Fukui, Japan. E-mail: k-okahashi@med.kindai.ac.jp Accepted Nov 24, 2014: Epub ahead of print Nov 26, 2014

Ticks are vectors for a variety of diseases, including Lyme disease and Japanese spotted fever. Precise diagnosis of tick bite is crucial to reduce morbidity and mortality from such diseases. Excision should be carried out because the tick hypostome and tick attachment cement may remain in the bitten skin. The tick hypostome is a rod-like, mouth-associated organ arising at the base of the beak. Tick attachment cement enables ticks to remain attached to the host during the prolonged feeding period of 4–8 days and prevents host immune response molecules from coming into contact with the tick hypostome (1). Dermoscopy has been used to detect ticks and the tick's mouthparts anchored to the skin (2–5).

We described here a case of tick bite with attachment cement and a feeding cavity containing the hypostome in the deep dermis of the penis. This case emphasizes the need for deep excision of tick bite lesions.

# CASE REPORT

In July 2013 a 29-year-old man presented with a slightly painful lesion 4 days after a tick bite on his penis, while on a trip to the mountains of Hyogo, Japan. He had noticed a tick biting his penis, and he removed it. Physical examination revealed a slightly painful, swollen, erythematous lesion with a tiny cen-

tral blackish stinger located in the penile tissue (Fig. 1a). Dermoscopy revealed a distinct blackish stinger (Fig. 1b), probably the tick's mouthparts, anchored to the skin. The lesion was subsequently excised.

Haematoxylin and eosin staining revealed formation of a crust on the surface of the skin, an infiltration of inflammatory cells of neutrophils and eosinophils in the superficial dermis, and an eosinophilic homogeneous substance with central lucid region in the deep dermis (Fig. 1c). Higher magnification of the lower dermis revealed the tip of the serrated hypostome of the tick in the central lucid region and the peripheral eosinophilic homogeneous tick attachment cement (Fig. 1d). Minocycline hydrochloride 200 mg/day was administered orally for 2 weeks. The patient reported no other symptoms after excision.

## DISCUSSION

Histopathological features of tick attachment sites in animals include epidermal hyperplasia, discrete inflammatory oedema, haemorrhage, and vascular dilation of the dermis (6). In parasitized animals, tick attachment cement can be observed under the stratum corneum and the granular layer of the epidermis (6). Some histopathological specimens show a feeding cavity filled with dead

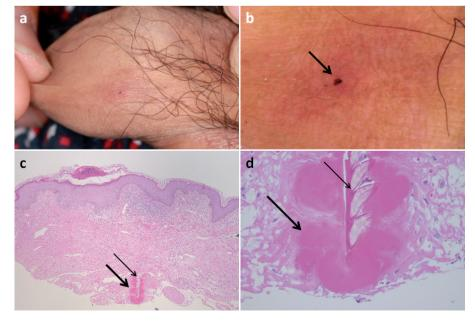

© 2015 The Authors. doi: 10.2340/00015555-2021 Journal Compilation © 2015 Acta Dermato-Venereologica. ISSN 0001-5555

Fig. 1. (a) Clinical presentation of tick bite lesion of the penis. (b) Dermoscopy of the lesion, revealing a blackish stinger (arrow) suggestive of the tick's mouthparts anchored to the skin. (c) Haematoxylin and eosin staining showing formation of a crust on the surface of the skin, an infiltration of inflammatory cells in the superficial dermis, and an eosinophilic homogeneous substance (bold arrow) with a central lucid region (thin arrow) in the deep dermis (original magnification,  $\times 40$ ). (d) Higher magnification of the lower dermis revealed the tip of the serrated hypostome of the tick in the central lucid region (thin arrow) and the peripheral eosinophilic homogeneous substance of tick attachment cement (bold arrow) (original magnification, ×400).

cells, debris, and neutrophils (6). Castelli et al. (7) summarized 25 human cases of tick bites and reported the histological features of tick attachment cement anchoring the mouthparts to the skin and a mild infiltration of inflammatory cells with dilated vessels and extravasations in the upper dermis. They clearly showed tick attachment cement expanding both vertically across the epidermis and horizontally between the prickle and the horny layers of the epidermis (7). Compared with previous cases in animals and humans, the presence of tick attachment cement in the deep dermis in our case highlights the need for complete excision to remove the component that could mediate infectious disorders.

Tick bites of the penis have rarely been reported (5, 8-10). The skin of the penis is among the thinnest in humans. We surmise the following events occurred in our case: the tick inserted and anchored the hypostome to the skin; in accordance with its length, the tip of the hypostome penetrated the deep dermis where it deposited attachment cement.

#### REFERENCES

1. Bishop R, Lambson B, Wells C, Pandit P, Osaso J, Nkonge C, et al. A cement protein of the tick Rhipicephalus appen-

diculatus, located in the secretory e cell granules of the type III salivary gland acini, induces strong antibody responses in cattle. Int J Parasitol 2002; 32: 833–842.

- Oiso N, Kawara S, Yano Y, Kawada A. Diagnostic effectiveness of dermoscopy for tick bite. J Eur Acad Dermatol Venereol 2010; 24: 231–232.
- Oiso N, Nakano A, Yano Y, Kawada A. The diagnostic usefulness of dermoscopy for identifying six-legged larval ticks. Ticks Tick Borne Dis 2010; 1: 197–198.
- Matsuda M, Oiso N, Yano Y, Kawada A. Dermoscopy for tick bite: reconfirmation of the usefulness for the initial diagnosis. Case Rep Dermatol 2011; 3: 94–97.
- Ramot Y, Zlotogorski A, Mumcuoglu KY. Brown dog tick (Rhipicephalus sanguineus) infestation of the penis detected by dermoscopy. Int J Dermatol 2012; 51: 1402–1403.
- 6. Lima e Silva MF, Szabó MP, Bechara GH. Microscopic features of tick-bite lesions in anteaters and armadillos: Emas National Park and the Pantanal region of Brazil. Ann N Y Acad Sci 2004; 1026: 235–241.
- 7. Castelli E, Caputo V, Morello V, Tomasino RM. Local reactions to tick bites. Am J Dermatopathol 2008; 30: 241–248.
- 8. Brunnet W. Wood ticks found on the penis: case reports. Br J Vener Dis 1939; 15: 55–56.
- 9. Yamada Y, Dekio S, Jidoi J, Isobe A, Shiwaku K, Yamane Y. A case of tick bite from Amblyomma testudinarium on the glans penis. J Dermatol 1996; 23: 136–138.
- Utting D, Harrison N. Wood tick. Emerg Med J 2007; 24: 736.