QUIZ SECTION

Multilocular Facial Necrosis in a Young Boy: A Quiz

Barbara MIERNIK¹, Federica CASETTI¹, Marcus PANNING², Daniela HUZLY², Hermann MEYER³ and Kristin TECHNAU-HAFSI¹ ¹Department of Dermatology and Venereology, ²Institute of Virology, University Medical Centre, Hauptstraße 7, DE-79104 Freiburg, and ³Bundeswehr Institute of Microbiology, Munich, Germany. E-mail: barbara.miernik@uniklinik-freiburg.de

A 16-year-old boy presented with multilocular necrotizing eschar-like facial ulceration, which had first manifested as a solitary red papule, gradually transforming into a blister. Similar lesions had subsequently appeared on his chin and nostrils. A trial of antibiotics (amoxicillin, clavulanic acid, cefuroxime) combined with antiseptic local treatment was administered with no improvement. On examination, the patient showed painless, umbilicated lesions with central necrosis (on the left earlobe, chin, and nostrils) and left-sided painful cervical and submandibular lymphadenopathy (Fig. 1). He reported general, flu-like malaise and a single episode of fever. He had no atopic predisposition and had received all intended childhood vaccinations. The patient lived on the countryside with 2 cats, which were reported to be healthy. Serology work-up was normal (no herpes simplex virus or tuberculosis. Bartonella henselae IgG titre was elevated). A biopsy revealed necrosis with eosinophilic intracytoplasmic inclusion bodies. Computed tomography of the head excluded cartilage involvement. Microbiological examination showed massive colonization of Staphylococcus aureus.

What is your diagnosis? See next page for answer.

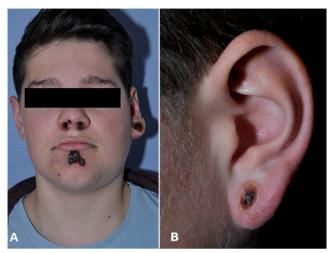

Fig. 1. Clinical features. (A) Multilocular facial ulceration on the left ear lobe, chin and both nostrils, covered with a black eschar and accompanied by extensive left-sided lymphadenopathy. (B) Left ear lobe with umbilicated necrosis (on day of first presentation). The patient has granted permission to publish these photographs.

ANSWERS TO QUIZ

Multilocular Facial Necrosis in a Young Boy: A Comment

Acta Derm Venereol 2017; 97: 299-301

Diagnosis: Cowpox virus infection (CPXV)

The histological presence of eosinophilic intracytoplasmic inclusion bodies is pathognomonic for an infection with orthopoxvirus (OPV) (1, 2) (**Fig. 2**).

The cytopathogenic agent was isolated using cell cultures. Virus culture and biopsy samples were both positive for an OPV by applying 2 polymerase chain reaction (PCR) assays. Amplicon sequencing confirmed a CPXV infection. OPV-specific antibodies (1:80) were found in a plaque-reduction assay and by indirect immunofluorescence. Although the patient's cat had no visible cutaneous lesions, and a mouth swab from the cat was PCR-negative, detection of OPV antibodies implies that the cat had transmitted the virus. Superinfection with *Staphylococcus aureus* caused an infra-auricular lymphatic abscess, which was treated surgically and with antibiotics. The boy's lesions healed approximately 8 weeks later with hypertrophic scarring.

CPXV belong to the Poxviridae family, genus Orthopoxvirus, which also includes variola (the causative agent of smallpox), vaccinia and monkeypox virus. Human CPXV infections have been described only in Europe and Western Asia. Rodents, especially voles and wood mice, are considered the primary reservoir (3). Transmission to humans occurs through skin lesions by infected domestic animals (cats, rats, circus animals). The incidence of CPXV infection, e.g. among domestic cats, is high; it is estimated at 2% in Germany (4), 4% in Austria (5), 5% in Denmark (6) and 10.1% in Norway (7). Peak contamination times are between August and October, correlating with large populations and high activities of rodents (1, 8). Lesions are found in correspondence with the area of intense contact with animals, predominantly the arms and shoulders and, rarely, the face. So far, 1 case of infection via the mucosa, resulting in facial

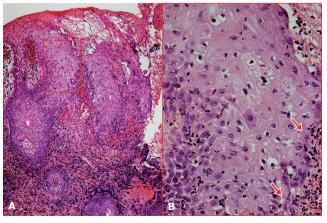

Fig. 2. Biopsy of the chin (haematoxylin and eosin staining). (A) Extensive intercellular and intracellular oedema with necrosis of epidermis (100× magnification) and (B) eosinophilic intracytoplasmic inclusion bodies in necrotic keratinocytes (400× magnification).

cellulitis, has been reported (9). The majority of cases are characterized by a solitary lesion. Multiple efflorescences, as seen in our case, are very rare and occur either via multiple primary inoculation sites, autoinoculation or lymphatic spread with a sporotricoid distribution (10). Transmission by autoinoculation results mainly in ocular lesions, but is rarely documented on the skin, as occurred in our case. Person to person transmission has not been reported.

The clinical hallmark of a CPXV infection is a red papule, evolving through a vesicle, and a haemorrhagic stage into a necrotic ulcer, often accompanied by lymphadenopathy, fever and general malaise (9, 11). PCR, from a vesicle fluid or lesional eschar, is currently considered the method of choice to diagnose a CPVX infection. Electron microscopy also allows rapid diagnosis, but is limited by its availability and cannot distinguish different OPV species (11, 12).

In most cases, CPXV infections are a self-limiting disease, healing spontaneously within 6-12 weeks by scarring. Therefore, a substantial number of human CPXV infections might go undetected or be misdiagnosed. However, generalized and even lethal CPXV courses have been described in immunocompromised patients or individuals with atopic or Darier's disease (1, 13). No specific treatment is currently available. Supportively, local antiseptics, non-steroidal antirheumatic drugs, surgical debridement and antibiotics for preventing superinfection may be considered. Cidofovir, an inhibitor of viral DNA-polymerase approved for treatment of cytomegalovirus-associated retinitis in patients with HIV, has been proven efficient against OPV infections; however, its use is limited by nephrotoxic side-effects (2). Today, the oral drug tecovirimat (previously known as ST-246) might be used as a promising post-exposure therapeutic treatment for OPV disease. Small pox vaccination might have provided cross-immunity against CPXV in the past (13). The abandonment of mandatory vaccination programmes in the late 1970s, and the raising of clinical awareness, might have led to an increasing number of CPXV infections being diagnosed (14).

The primary differential diagnosis in a case of unclear necrotizing lesions should include severe bacterial dermatitis, necrotizing herpes simplex virus (HSV) infection, atypical cutaneous mycobacteriosis (TBC), lymphomatoid papulosis and cutaneous anthrax (1, 8). If the patient has a history of animal contact, diagnosis of cat-scratch disease and CPXV infection should be also considered.

ACKNOWLEDGEMENTS

The authors would like to thank Robert Fux (Department of Veterinary Sciences, Ludwig-Maximilians-University of Munich) for providing technical assistance and analysing veterinary samples. The article processing charge was funded by the German Research Foundation (DFG) and the Albert Ludwigs University Freiburg in the funding programme Open Access Publishing.

REFERENCES

 Hawranek T, Tritscher M, Muss WH, Jecel J, Nowotny N, Kolodziejek J, et al. Feline orthopoxvirus infection transmitted

from cat to human. J Am Acad Dermatol 2003; 49: 513-518. 2. Quenelle DC, Collins DJ, Kern ER. Cutaneous infections of

- mice with vaccinia or cowpox viruses and efficacy of cidofovir. Antiviral Res 2004; 63: 33-40.
- 3. Hobi S, Mueller R, Hill M, Nitsche A, Löscher T, Guggemos W, et al. Neurogenic inflammation and colliquative lymphadenitis with persistent orthopox virus DNA detection in a human case of cowpox virus infection transmitted by a domestic cat. Br J Dermatol 2015; 173: 535-539.
- 4. Czerny CP, Wagner K, Gessler K, Mayr A, Kaaden OR. A monoclonal blocking-ELISA for detection of orthopoxvirus antibodies in feline sera. Vet Microbiol 1996;52: 185-200.
- 5. Nowotny N. [Serologic studies of domestic cats for potential human pathogenic virus infections from wild rodents]. Zentralbl Hyg Umweltmed 1996; 198: 452-461.
- 6. Vestergaard L, Vinner L, Andersen KE, Fomsgaard A. Identification of cowpox infection in a 13-year-old Danish boy. Acta Derm Venereol 2008; 88: 188-190.
- 7. Tryland M, Sandvik T, Mehl R, Bennett M, Traavik T, Olsvik O. Serosurvey for orthopoxviruses in rodents and shrews from Norway. J Wildl Dis 1998; 34: 240-250.

- 8. Baxby D, Bennett M, Getty B. Human cowpox 1969-1993: a review based on 54 cases. Br J Dermatol 1994; 131: 598-607.
- 9. Pahlitzsch R, Hammarin A-L, Widell A. A case of facial cellulitis and necrotizing lymphadenitis due to cowpox virus infection. Clin Infect Dis 2006; 43: 737-742.
- 10. Vestergaard L, Vinner L, Andersen KE, Fomsgaard A. Identification of cowpox infection in a 13-year-old Danish boy. Acta Derm Venereol 2008; 88: 188-190.
- 11. Schupp P, Pfeffer M, Meyer H, Burck G, Kölmel K, Neumann C. Cowpox virus in a 12-year-old boy: rapid identification by an orthopoxvirus-specific polymerase chain reaction. Br J Dermatol 2001; 145: 146-150.
- 12. Haenssle HA, Kiessling J, Kempf VA, Fuchs T, Neumann C, Emmert S. Orthopoxvirus infection transmitted by a domestic cat. J Am Acad Dermatol 2006; 54: S1-S4.
- 13. Vogel S, Sárdy M, Glos K, Korting HC, Ruzicka T, Wollenberg A. The Munich outbreak of cutaneous cowpox infection: transmission by infected pet rats. Acta Derm Venereol 2012; 92: 126-131.
- 14. Nitsche A, Pauli G. Sporadic human cases of cowpox in Germany. Euro Surveill 2007; 12: E070419.