### SHORT COMMUNICATION

## Melanoma in Segmental Naevus Spilus: A Case Series and Literature Review

Monica C. T. BOOT-BLOEMEN<sup>1</sup>, Wim J. A. DE KORT<sup>2</sup>, Lidwine M. T. VAN DER SPEK-KEIJSER<sup>3</sup> and Nicole A. KUKUTSCH<sup>4\*</sup> Departments of Dermatology, <sup>1</sup>Utrecht University Medical Centre, Utrecht, <sup>2</sup>Amphia Hospital, Breda, <sup>3</sup>Bravis Hospital, Roosendaal, and <sup>4</sup>Leiden University Medical Centre, Postbus 9600, NL-2300 RC Leiden, The Netherlands. \*E-mail: N.A.Kukutsch@lumc.nl Accepted Mar 15, 2017; Epub ahead of print Mar 15, 2017

Naevus spilus (NS) is characterized by congenital or acquired darkly pigmented macules and papules with background hyperpigmentation. It usually presents as a single lesion, but can be multiple. and may be distributed in a zosteriform pattern along a dermatome (1). NS has also been described in association with an epidermal naevus and scoliosis (1). The prevalence of NS in the general population is estimated to be 0.2–2.3%. Frequent locations are the trunk and lower limbs (2-5). NS occur in all skin types (3). Somatic activating HRAS mutations were identified recently as the potential underlying cause of small single NS, which separates them from the congenital melanocytic naevi that show NRAS or BRAF mutations (6, 7).

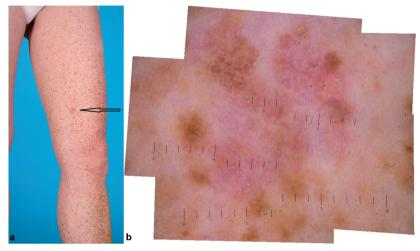

**Fig. 1. Patient 2.** (a) Segmental naevus spilus on the left leg, melanoma indicated by the arrow. (b) Dermatoscopy of the melanoma on left leg. The scale is in mm.

Malignant transformation of a NS is rare. In 1957, Perkinson described for the first time a melanoma appearing in NS in a patient with neurofibromatosis (8). Since then, several cases have been reported of *in situ* melanoma developing in NS (2, 4, 5, 9–30).

This article focusses on patients with segmental NS. They can show a flag-like, block-like or chequerboard café-au-lait pattern with superimposed naevi increasing in number during childhood and adolescence (31). The prevalence of segmental NS or the incidence of melanomas occurring within the NS has not been well studied.

# **METHODS**

Patients with segmental NS >20 cm were collected from the database (January 2004 to December 2015) of the department of dermatology, Leiden University Medical Centre, the Netherlands. Clinical records were reviewed for initial presentation, changes during follow-up and results of biopsies or excisions. Photographic documentation was observed. Patients with NS-type congenital naevi, which were described recently as a specific subtype of congenital naevi were excluded (32). A review of the literature (Pub-Med search 1936–September 2015, Search ((((("nevus spilous") OR "naevus spilous") OR "naevus spilous") OR "review of the literature (Pub-Med search 1936–September 2015, Search ((((("nevus spilous") OR "naevus spilous") OR "speckled lentiginous nevus") was performed.

### **RESULTS**

Five patients with segmental NS > 20 cm were included; 2 men and 3 women with a mean age of 45.8 years at

first follow-up (Table SI1 and Fig. 1). The back was the most common site of the NS. Two patients had NS smaller than 40 cm in diameter and 3 patients had NS larger than 40 cm. Two patients had congenital NS and 3 patients developed NS during childhood. Follow-up ranged from 10 to 120 months. Four invasive melanomas and one melanoma *in situ* appeared in 3 of our 5 patients. Three melanomas developed within the NS; patient 2 developed a melanoma within the NS on the leg, patient 3 developed 2 melanomas within the NS on the back and arm. In patient 3 a melanoma developed outside of the NS on the back. The melanoma in situ developed within the NS of patient 1 on the back. Melanomas were excised following the standard protocols, and histopathological investigation confirmed the diagnosis. In our cases, histopathology showed 2 superficial spreading melanomas; the subtypes of the other melanomas were unknown.

A review of the literature showed 11 other publications with segmental NS and melanoma (5, 11–13, 19, 27, 28, 33–36). However, it sometimes remained unclear whether a large or segmental NS was described.

#### **DISCUSSION**

We describe here 5 patients with NS >20 cm with a segmental distribution. Three of 5 patients developed

1https://doi.org/10.2340/00015555-2646

melanomas within and outside of the NS. Previously, NS were regarded as having no malignant potential; however, several reports of melanomas developing in NS have been published. From (37) reported that during 15 years of practice only 3 patients were found with melanoma within a NS. It was suggested that the malignant potential of NS appears to be 0.13% (9). Another group found no major risk of melanomas arising within NS (38). However, the number of patients with a NS was small: 27 of the 2.134 patients with a melanoma presented with a NS (all <20 cm) in a different body region than the melanoma. A comparable study could not demonstrate NS as an important marker for melanoma risk: no significant difference was seen in the prevalence of NS between patients with cutaneous melanoma and controls from general dermatology outpatients (39). The number of patients with large NS (>20 cm) was not reported. A review of the literature revealed 16 other patients with segmental NS and a melanoma (5, 11–13, 19, 27, 28, 33–36).

The specific risk of melanoma in large segmental NS has not been studied in the literature so far. A former analysis of 4 case reports concluded that the risk of developing a malignancy in a NS seems to increase when its size is  $\geq 4$  cm (9). In our patients, melanoma developed in 2 out of 3 patients with segmental NS > 40 cm. Another risk factor seems to be time of appearance of the NS. Two studies reported that in the majority of melanoma cases the NS were congenital (27, 28). It has been suggested that acquired NS have a different behaviour in terms of malignancy compared with congenital NS (13). Melanomas in our case series developed in both congenital and acquired NS. Also, the risk of developing a melanoma might be higher when the type of NS is macular rather than papular (9, 40). Lastly, the majority of published case reports of melanomas in NS are of the type SSM (5, 9, 28), followed by nodular melanoma. In our study, 2 superficial spreading melanomas (SSM), one melanoma of unknown type and one melanoma in situ developed within the segmental NS in 3 patients, all with a Breslow thickness < 1 mm.

The risk for melanoma arising in giant congenital naevi (according to the definition as > 20 cm in adulthood) is reported to be 5–15% (41). Although further data from the literature are missing, the risk of melanoma arising in giant congenital naevi seems to be lower than in large segmental NS. The fact that the Leiden University Medical Centre is a tertiary referral centre might explain the high number of melanoma (60%) in our case series, as a selection bias may have occurred; however, we think that most cases with a large segmental NS will be referred to our institution since our centre is the reference centre for the Netherlands.

Based on the case series reported here and the current literature, it appears that the risk of developing a melanoma in patients with (segmental) NS increases

with lesions >40 cm, harbouring a significant risk for the development of melanoma. It is unknown if the segmental distribution of NS contributes to the risk of melanoma. Since there are only reports on small case series, conclusions about other risk factors are speculative. Guidelines for the management of NS are lacking. We recommend following up patients with large segmental NS at least once per year with the aid of detailed photographs. Patients should be instructed how to perform self-examination. Suspicious lesions should be biopsied and sent for histopathological evaluation. An international database of large NS and multicentre studies on prevalence and risk factors of melanoma in (segmental) NS are needed to further characterize these patients and develop proper guidelines.

The authors declare no conflicts of interest.

## REFERENCES (complete reference list in Appendix S11)

- Baroni A, Staibano S, Russo T, Piccolo V, Satriano RA, Vozza A, et al. Verrucous epidermal naevus and naevus spilus associated with lower limb asymmetry and right bundle-branch block: a case of phacomatosis pigmentokeratotica? Clin Exp Dermatol 2012; 37: 74-75.
- 2. Tavoloni Braga JC, Gomes E, Macedo MP, Pinto C, Duprat J, Begnami MD, et al. Early detection of melanoma arising within nevus spilus. J Am Acad Dermatol 2014; 70: e31–e32.
- 3. Sigg C, Pelloni F, Schnyder UW. Frequency of congenital nevi, nevi spili and cafe-au-lait spots and their relation to nevus count and skin complexion in 939 children. Dermatologica 1990; 180: 118–123.
- Corradin MT, Zattra E, Fiorentino R, Alaibac M, Belloni-Fortina A. Nevus spilus and melanoma: case report and review of the literature. J Cutan Med Surg 2010; 14: 85–89.
- Yoneyama K, Kamada N, Mizoguchi M, Utani A, Kobayashi T, Shinkai H. Malignant melanoma and acquired dermal melanocytosis on congenital nevus spilus. J Dermatol 2005; 32: 454–458.
- Sarin KY, McNiff JM, Kwok S, Kim J, Khavari PA. Activating HRAS mutation in nevus spilus. J Invest Dermatol 2014; 134: 1766–1768.
- Krengel S, Widmer DS, Kerl K, Levesque MP, Schiestl C, Weibel L. Naevus spilus-type congenital melanocytic naevus associated with a novel NRAS codon 61 mutation. Br J Dermatol 2016; 174: 642–644.
- Perkinson NG. Melanoma arising in a cafe au lait spot of neurofibromatosis. Am J Surg 1957; 93: 1018–1020.
- 9. Corradin MT, Giulioni E, Fiorentino R, Santeufemia DA, Re GL, Vettorello A. In situ malignant melanoma on nevus spilus in an elderly patient. Acta Dermatovenerol Alp Pannonica Adriat 2014; 23: 17–19.
- Vion B, Belaich S, Grossin M, Preaux J. Les aspects evolutifs du naevus sur naevus: revue de la literature à propos de 7 observations. Ann Dermatol Venereol 1985; 112: 813–819.
- Stern JB, Haupt HM, Aaronson CM. Malignant melanoma in a speckled zosteriform lentiginous nevus. Int J Dermatol 1990; 29: 583–584.
- 12. Bolognia JL. Fatal melanoma arising in a zosteriform speckled lentiginous nevus. Arch Dermatol 1991; 127: 1240–1241.
- Borrego L, Hernandez SJ, Baez O, Hernandez HB. Naevus spilus as a precursor of cutaneous melanoma: report of a case and literature review. Clin Exp Dermatol 1994; 19: 515–517.
- Breitkopf C, Ernst K, Hundeiker M. Neubildungen auf Naevus spilus. Hautarzt 1996; 47: 759–762.
- 15. Brufau C, Moran M, Armijo M. Naevus sur naevus: à propos de 7 observations, trois associées à d'autres dysplasies, et une à un mélanome. Ann Dermatol Venereol 1986; 113: 409–418.