

# Clinical and Histological Characteristics of Mycosis Fungoides and Sézary Syndrome: A Retrospective, Single-centre Study of 43 Patients from Eastern Denmark

Pia Rude NIELSEN¹, Jens Ole ERIKSEN¹, Ulrike WEHKAMP², Lise Maria LINDAHL³, Robert GNIADECKI⁴, Hanne FOGH⁴, Susanne FABRICIUS⁵, Michael BZOREK¹, Niels ØDUM⁶ and Lise Mette Rahbek GJERDRUM¹

<sup>1</sup>Department of Pathology, Zealand University Hospital, Roskilde, Denmark, <sup>2</sup>Department of Dermatology, University Hospital, Schleswig-Holstein, Kiel, Germany, <sup>3</sup>Department of Dermatology, Aarhus University Hospital, Aarhus, <sup>4</sup>Department of Dermatology, Bispebjerg and Frederiksberg Hospital, Copenhagen, <sup>5</sup>Department of Dermatology, Zealand University Hospital, Roskilde, and <sup>6</sup>Leo Foundation Skin Immunology Research Center, Department of Immunology and Microbiology, University of Copenhagen, Copenhagen, Denmark

Diagnosis of mycosis fungoides and Sézary syndrome can be very challenging. Clinical and histopathological data for patients with mycosis fungoides and Sézary syndrome in Denmark are limited. A retrospective study was performed in Region Zealand, Denmark from 1990 to 2016. A total of 43 patients with mycosis fungoides or Sézary syndrome were identified during the period. At the time of diagnosis the patients' mean age was 64.3 years and 74.5% had early-stage (≤IIA) disease. The mean time from onset of skin disease to diagnosis was 4.4 years. Surprisingly, 43% progressed to a higher disease stage, and risk of disease progression was higher for stage IB than IA (p=0.01). All cases displayed some degree of epidermotropism and the infiltrates consisted of pleomorphic lymphocytes with a T-helper (CD4+/CD8-) phenotype. This study describes, for the first time, all aspects of clinical and histopathological findings in patients with mycosis fungoides and Sézary syndrome in a well-characterized Danish cohort.

Key words: mycosis fungoides; Sézary syndrome; cutaneous T-cell lymphoma; non-Hodgkin lymphoma.

Accepted Oct 16, 2019; E-published Oct 17, 2019

Acta Derm Venereol 2019; 99: 1231-1236.

Corr: Pia Rude Nielsen, Department of Pathology, Zealand University Hospital, Sygehusvej 9, DK-4000 Roskilde, Denmark. E-mail: piarude@dadlnet.dk

Cutaneous T-cell lymphoma (CTCL) represents a complex group of disorders with various clinical manifestations, outcomes and therapeutic considerations.

Mycosis fungoides (MF) is the most common type of CTCL. MF represents more than 50% of all primary cutaneous lymphomas, and the reported incidence is up to 6.4 per million people per year in US (1). In early-stage disease, which can last for several years, MF presents as erythematous skin patches and/or plaques, often resembling benign inflammatory conditions. For many patients, the disease never progresses beyond this point; however, up to one-third of patients develop ulcerating tumours or erythroderma, and possible further dissemination of MF to the lymphoid system, blood and internal organs (2, 3).

Sézary syndrome (SS) is a rare subtype of CTCL, which is often considered as the leukaemic variant of MF. SS is

## **SIGNIFICANCE**

Clinical and histopathological data on the characteristics of patients with mycosis fungoides and Sézary syndrome in Denmark are limited. This retrospective study describes the epidemiological, clinical and histopathological features of 43 patients with mycosis fungoides and Sézary syndrome in the eastern part of Denmark during 1990 to 2016. Mean age and clinical stage at the time of diagnosis are in line with similar studies, but, surprisingly, 43% of the patients progressed to a higher disease stage. The risk of disease progression was higher for stage IB than IA.

defined as a combination of lymphadenopathy, exfoliative/ pruritic erythroderma and circulating neoplastic T cells in the blood (2). The clinical and histological presentation of MF/SS can be challenging due to similarities with several benign inflammatory diseases (4). The histopathological findings in MF are heterogeneous and can vary between patients and within the same patient (5, 6). In keeping with this, the diagnostic work-up is often prolonged and several biopsies are needed before a final diagnosis is reached (7). A diagnostic algorithm proposed by Pimpinelli et al. (8), and reviewed by Vandergriff et al. (9) based on clinical, histopathological, immunophenotypical and molecular parameters has been proposed to add diagnostic accuracy in early-stage disease. The aim of the present retrospective study was to characterize the clinical, epidemiological, histological, immunophenotypical and molecular findings, as well as therapeutic regimens, in patients with MF or SS, diagnosed in the region of Zealand in the eastern part of Denmark. In addition, differences in progression freesurvival (PFS) between stages IA and IB were analysed.

## **MATERIALS AND METHODS**

Patients and clinical data

This study is a retrospective, descriptive single-centre study of patients diagnosed with MF and SS in the region of Zealand, Denmark. From the National Pathology Register (Patobank), all patients who had been registered in Region Zealand from January 1990 to December 2016, with a histological diagnosis of MF, SS, CTCL, T-cell lymphoma, parapsoriasis en plaques, lymphomatoid papulosis, atypical lymphocytic infiltration and

lymphocyte infiltration were identified. Overall 78 patients with a putative diagnosis of MF or SS were found. After a systemic review of histological slides and clinical records 43 patients with histological and clinically verified MF and SS were identified (Fig. 1). The inhabitants of Region Zealand (currently 835.000) correspond to approximately one-sixth of the Danish population (currently 5.7 million). Clinical information regarding age, sex, clinical stage at the time of diagnosis, disease progression, treatment, co-morbidities, secondary malignancy and follow-up time were registered. The study was approved by the Regional Ethics Committee (SJ-603) and the Danish Data Protection Agency (REG-009-2017).

All patients were staged according to the latest European Organization of Research and Treatment of Cancer (EORTC) and International Society for Cutaneous Lymphomas (ISCL) classification in tumor-node-metastasis-blood and clinical stages (10). The initial skin biopsy was used for histopathological evaluation, but this biopsy did not necessarily represent the diagnostic biopsy in all cases.

## Histopathological and immunophenotypical evaluation

Haematoxylin and eosin (H&E)-stained slides from formalin fixed paraffin-embedded (FFPE) skin biopsies were re-evaluated for predefined histopathological features. The histological evaluation was performed blinded with regards to the clinical data. The histological assessment was performed by trained pathologists following international accepted morphological recommendations of MF (5, 8). The following histological criteria were: epidermotropism (scored as none, minor, moderate and strong), Pautrier's microabscesses (yes/no, defined as presence of  $\geq 3$  lymphocytes in epidermis), basal alignment of T-lymphocytes visualized by CD3 (yes/no, defined as  $\geq 4$  lymphocytes next to each other in the basal epidermis), ulceration of epidermis (yes/no), spongiosis (yes/ no), folliculotropism (yes/no), infiltrate density (scored as low: a few perivascular and/or dispersed lymphocytes in the superficial dermis; moderate: neither low nor dense; dense: a band-like lymphocytic infiltrate), infiltrate depth (scored as superficial, dermal, subcutaneous), infiltrate pattern (scored as band-like, perivascular or both), presence of atypical lymphocytes (epidermis, dermis or both) and large cells count (defined as twice the size of a normal lymphocyte; scored as < 10%, 10–50%, > 50%).

Due to the retrospective design of the study, it was only possible to access already available immunohistochemical slides. All

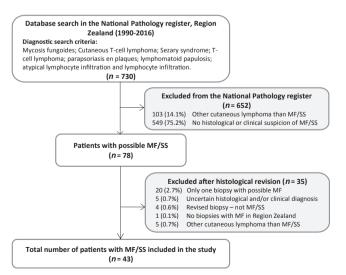

Fig. 1. Flowchart of inclusion and exclusion of patients in the study cohort.

immunostains performed on the first biopsy were evaluated and scored semiquantitatively by visual inspection. The expression of CD3, CD4, CD5, CD7, CD8, CD20 and CD79a were scored in 4 categories: no/minor expression ( $\leq 25\%$  positive cells), low expression (26–50% positive cells), moderate expression (51–75% positive cells) and high expression (>75% positive cells). CD30 was slightly differently scored in 4 categories: no/ minor expression ( $\leq 5\%$ ), low expression (6–20%), moderate expression (21–50%) and high expression (>50%). The score was performed as percentage of positive lymphocytes in the population of all lymphocytes. The Ki-67 proliferation index was counted in hotspots of 200 positive lymphocytes (magnification ×400) in the dermal compartment, excluding counting the lymphocytes in hair follicles, sweat glands and vessels.

T-cell receptor (TCR) gene re-arrangement analysis was performed according to the Biomed-2 protocol (11).

### Statistical analysis

Statistical analysis was performed using SPSS version 24 software (IBM Corporation, Armonk, NY, USA). Baseline characteristics were described using median, standard deviation (SD) and means with ranges for the continuous variables, and numbers with percentage frequencies for the categorical variables. PFS curves were calculated according to the Kaplan-Meier method and compared using the log-rank test. Analyses of PFS, first disease progression (>IIA) or MF-related death were considered as an event.

### **RESULTS**

## Patient demographic and clinical characteristics

Forty-three patients with clinically and histologically verified MF or SS were identified during the period 1990 to 2016 in Region Zealand, Denmark. All data regarding demographics, clinical presentation and follow-up are summarized in **Table I**. The mean age at the time of diagnosis was 64.3 years (range 31–83 years) and the male to female ratio was almost equal (1:1.1). At the time of diagnosis 32 (74.4%) of the patients were diagnosed in early-stage disease (IA–IIA), and advanced-stage disease (IIB–IVB) was encountered in only 7 patients (16.3%) at the time of diagnosis. In 4 patients, the disease stage could not be specified due to lack of data in the medical record. Clinical and histological variants of MF included classical MF (86.1%), folliculotropic MF (2.3%) and erythrodermic MF (2.3%). Four patients (9.3%) were diagnosed with SS. Time from the reported onset of skin disease to the diagnosis ranged from 0.25 to 23 years (mean 4.4 years). The mean number of biopsies to establish the diagnosis was 3.14, ranging from 1 to 9 biopsies. Mean follow-up time from diagnosis to last follow-up was 7.5 years (range 0.5-33 years). Almost half (43%) of the patients experienced disease progression and the mean time to progression was 47.7 months (range 1–168 months). Thirteen patients (30.2%) were dead and 7 (16.2%) of these died of MFrelated infections. Other causes of death were primarily due to other malignancies. Our study population exhibited a wide range of co-morbidities, with cardiovascular and endocrinological diseases being the most prevalent. Three patients experienced hypothyroidism as a side-effect to

Table I. Demographic and clinical characteristics of 43 patients with mycosis fungoides and Sézary syndrome

Characteristics	Values
Age at time of diagnosis, years, median (range)	67.0 (31-83)
Mean±SD	$64.3 \pm 11.4$
Sex (male/female), n (%)	21 (40.0)
Male Female	21 (48.8) 22 (51.2)
Clinical stage at time of diagnosis, n (%)	22 (31.2)
IA	18 (41.9)
IB	14 (32.6)
IIA	0
IIB	3 (7.0)
III	3 (7.0)
IVA/IVB	1 (2.3)
No data	4 (9.3)
T-stage at time of diagnosis, $n$ (%)	
T1	18 (41.9)
T2 T3	14 (32.6)
13 T4	3 (7.0) 4 (9.3)
No data	4 (9.3)
Mycosis fungoides variants, n (%)	1 (3.3)
Classical	37 (86.1)
Folliculotropic	1 (2.3)
Erythrodermic	1 (2.3)
Sézary syndrome <sup>a</sup>	4 (9.3)
Time from onset of skin disease to initial mycosis fungoides	4.4 (0.25-23)
diagnosis, years, mean (range) <sup>b</sup>	
Biopsies taken before final diagnosis, <i>n</i> , mean (range), median	3.14 (1-9), 3.0
Initial treatment, $n$ (%) <sup>c</sup>	
Topical steroids	16 (32)
Psoralen plus ultraviolet A	1 (2.0)
Ultraviolet B	4 (8.0)
Methotrexate Interferon alpha	1 (2.0) 1 (2.0)
Topical pimecrolimus	1 (2.0)
BCNU	1 (2.0)
Photopheresis	1 (2.0)
Other	2 (4.0)
No treatment	4 (8.0)
No data	18 (36)
Co-morbidities, n (%) <sup>c</sup>	
Chronic obstructive pulmonary disease	2 (3.9)
Asthma/allergic rhinitis	2 (3.9)
Cardiovascular diseases	8 (15.7)
Type 2 diabetes mellitus	3 (5.9)
Hypothyroidism	3 (5.9)
Other <sup>d</sup>	6 (11.8)
None	13 (25.5)
No data	14 (27.5)
Other cancers, n (%) <sup>c</sup> Basal cell carcinoma of the skin	3 (6.5)
Squamous cell carcinoma of the skin	4 (8.7)
Breast cancer	2 (4.3)
Lung cancer	2 (4.3)
Diffuse large B-cell lymphoma	1 (2.2)
Chronic lymphocytic leukaemia	1 (2.2)
Other <sup>e</sup>	6 (13.0)
None	27 (58.7)
Follow-up time, years, mean (range)	7.5 (0.5–33)
Time to progression, months $(n=18)$ , mean (range)	47.7 (1-168)
Alive, n (%)	30 (69.8)
Mycosis fungoides-related deaths, $n$ (%)	7 (16.2)
Died of other course/unknown course, n (%)	6 (14.0)

 $^{a}$ At the time of diagnosis, one patient was in clinical stage IVA, 2 patients in clinical stage III and one patient with no clinical data available.  $^{b}n=27$ , there are no available data on onset of skin disease in 14 patients.  $^{c}$ Some patients have more than one initial treatment, co-morbidity and 2 or more other types of cancer, therefore the total number of these exceeds the number of patients in the study.  $^{d}$ hypercholesterolaemia, chronic renal disease and depression.  $^{e}$ soft tissue sarcoma, gynaecological and urological cancers BCNU: carmustine: SD: standard deviation.

the lymphoma treatment. None of the patients had HIV or chronic inflammatory diseases. Overall, 16 patients (37.2%) had or were later diagnosed with a secondary malignancy. Patients primarily had basal cell carcinoma (BCC) and squamous cell carcinoma (SCC) of the skin. Two patients were diagnosed with SCC, one patient with BCC and one patient with both BCC and SCC in the phototherapy-treated areas. Two patients were diagnosed with either BCC or SCC prior to the diagnosis of MF. Other cancers included soft-tissue sarcoma, breast, lung, bladder and uterine carcinoma and other haematological cancers (Table I). There was no report of melanoma in the cohort.

## Initial and overall treatment in the study cohort

An overview of the initial treatment modalities is shown in Table I. Topical steroids were given at the time of the primary biopsy in 16 (32%) cases. Phototherapy, ultraviolet B (UVB) and psoralen plus ultraviolet A (PUVA) alone, or in combination with topical corticosteroids, were used in 4 patients with clinical stage IA or IB. An erythrodermic patient (stage III) received a combination of UVB and topical steroids as the initial treatment, and she subsequently received methotrexate with full remission. One patient was initially misdiagnosed with granulomatosis with polyangiitis and therefore treated with cyclophosphamide. In summary, the different therapy regimens included topical treatments with corticosteroids and pimecrolimus, UVB, PUVA, prednisolone, localized radiation therapy, total skin electron beam (TSEB) radiation, photopheresis, interferon-α, bexarotene, mycophenolic acid, azathioprine, cyclosporine, acitretin, carmustine, systemic chemotherapies (methotrexate, R-CHOP and CHOEP). Finally, one patient was treated with allogenic haematopoietic stem cell transplantation. Unfortunately, the patient died of graft versus host disease.

## Histopathological findings

The histopathological findings of the first skin biopsies are shown in **Table II**. In 14/43 (32.6%) of cases the first biopsy was diagnostic for MF.

All biopsies displayed some degree of epidermotropism and, to a minor degree, in most cases 28/43 (65.1%). Pautrier's microabscesses were present in 16/43 (37.2%) and basal alignment were seen in 17/43 (39.5%) of the cases. In all primary biopsies, the infiltrate constituted of small-medium pleomorphic lymphocytes with few or no larger cells (<10%). In sequential biopsies, 2 patients developed large cell transformation. Twenty-eight cases (65.1%) revealed a superficial dermal infiltrate and the remaining 15 (34.9%) displayed a deeper dermal infiltrate. Mean infiltrate thickness was 0.74 mm (range 0.12–2.8 mm). The infiltrate pattern of infiltration was band-like in 10 cases, perivascular in 8 cases, and a combination of both in 25 biopsies. The majority of cases (83.7%) presented with low or moderate infiltrate density. Seven cases (16.3%) displayed a dense

Table II. Histopathological characteristics in the first available biopsy of 43 patients with mycosis fungoides and Sézary syndrome in Region Zealand

Characteristics	n (%)
Epidermotropism	(,
None	0
Minor	28 (65.1)
Moderate	15 (34.9)
Strong	0
Pautrier's microabscesses	O
No	27 (62.8)
Yes	16 (37.2)
Basal alignment	10 (37.12)
No	26 (60.5)
Yes	17 (39.5)
Ulceration	1, (53.5)
No	43 (100)
Yes	0
Spongiosis	
No	18 (41.9)
Yes	25 (58.1)
Folliculotropism <sup>a</sup>	,
No	5 (31.3)
Yes	11 (68.7)
Infiltrate density	(** )
Low	19 (44.2)
Moderate	17 (39.5)
Dense	7 (16.3)
Infiltrate depth	, ,
Superficial	28 (65.1)
Dermis	15 (34.9)
Subcutaneous	0
Dermal infiltrate pattern	
Band like	10 (23.3)
Perivascular	8 (18.6)
Band and perivascular infiltrate pattern	25 (58.1)
Atypical lymphocytes	
Only in epidermis	10 (23.3)
Only in dermis	3 (7.0)
Both in epidermis and dermis	16 (37.2)
None	14 (32.6)
Large cells	
< 10%	43 (100)
10-50%	0
> 50%	0

<sup>&</sup>lt;sup>a</sup>n=27, no hair follicles were present in the examined histological slides.

infiltrate pattern in their primary biopsy. Follicular epitheliotropism/exocytosis was seen in 11 out of 16 cases. In 27 cases, folliculotropism could not be evaluated due to lack of hair follicles. The original histological diagnoses of the first skin biopsy in Region Zealand were distributed as MF (27.9%), suspicious for MF (16.3%), non-specified dermatitis (37.2%), atypical lymphocytic infiltration (9.3%), parapsoriasis en plaques (2.3%), lymphomatoid papulosis (2.3%) and guttate psoriasis (4.7%).

# Immunohistochemical findings

Immunohistochemical staining revealed in 15/15 (100%) tested cases a T-helper phenotype with CD4+/CD8-. The pan T-cell marker CD3 was preserved in 40/40 (100%) tested cases; however, a partial loss of CD5+ and CD7+ was observed in 1/15 (6.7%) and 6/8 (75%) tested cases, respectively. B cells were present in 20/20 (100%) tested cases (range 10–30% of the infiltrate). One case showed a high degree of (>75%) of CD20+ cells. These B cells were both diffusely distributed and/or seen in small no-

dular infiltrates in dermis. Scattered CD30<sup>+</sup> cells were observed in 13/14 (92.9%) tested cases, all at a percentage lower than 50%. Proliferation rate, indicated by Ki-67, was  $\leq$ 50% in the tested cases (n=7).

## T-cell receptor clonality findings

This study has been conducted retrospectively and data regarding TCR gene rearrangement were available in only 21/43 (48.8%) of the patients. TCR clonality was detected in 20 patients, with one patient having an inconclusive result.

## Progression-free survival between stage IA and IB

PFS was compared between patients in stages IA and IB. PFS was defined as time to first disease progression (>IIA) or death due to MF. The median time to disease progression was 8.0 years for all patients in stage IA or IB. The risk of disease progression was significantly higher for stage IB compared with stage IA (p=0.01) (Fig. 2). In the overall follow-up time 27.8% (5/18) of patients with stage IA and 71.4% (10/14) with stage IB progressed to a higher disease stage than IIA.

### **DISCUSSION**

This is the first Danish study to describe patients with MF and SS from initial biopsy to final follow-up in a single centre. The mean patient age in this study was 64.3 years, which is a little higher than reported previously (12, 13). In addition, the current study found a slightly higher prevalence of women diagnosed with MF, compared with most epidemiological reports claiming a male predominance (12, 14, 15). In agreement with a similar study from Sweden, mean time from onset of skin disease to established MF diagnosis was 4.4 years. Likewise, the distribution of clinical stage at initial diagnosis of MF was quite similar

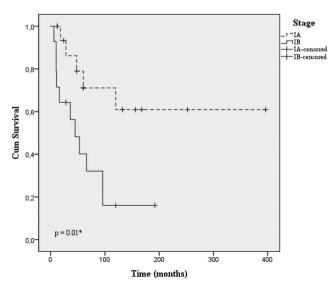

Fig. 2. Kaplan–Meier curve for progression-free survival (PFS) for stages IA (n = 18) and IB (n = 14) in the study cohort. \*Log-rank test.

(16). Surprisingly, 43% of our study cohort progressed to a higher disease stage. This is in conflict with similar studies where disease progression is reported in approximately one-third of patients (13, 16, 17). A large study from the USA found that only 11.6% of their patients progressed to a higher disease stage (12). In Denmark, all biopsies in the diagnostic work-up and monitoring of patients are recorded in the National Pathology registry (Patobank). In addition, medical records are available for physicians involved in patient management and clinical progression, e.g. tumour development is recorded in the medical records, but unfortunately not always biopsied. In keeping with this, a false tumour-stage MF may be recorded in the medical journal. Also, any variation in numbers has a profound impact in our small study cohort. In 2 patients, disease progression date was absent, which might result in a slightly increased progression percentage in our cohort. There is currently no uniform definition for disease progression in CTCL (18, 19).

As expected, time to disease progression in the current study was lower for patients in stage IB than IA. This reflects previous observations, where risk of disease progression is associated with the severity of the initial disease stage (14, 15). Clinical prognostic factors, such as patient's age, sex, extracutaneous disease, T-classification, large cell transformation and elevated lactate dehydrogenase (LDH) at the time of diagnosis are considered and validated as prognostic factors (12, 14, 15). Unfortunately, LDH serum levels were not taken in the diagnostic work-up in the majority of our patients and therefore no conclusion could be drawn regarding LDH at the time of diagnosis. None of the patients had large-cell transformation at the time of diagnosis. A recently published study by Lindahl et al. (20) identified a miRNA classifier as an effective prognostic tool in detecting patients with early-stage MF at risk of progression. Moreover, Wehkamp et al. (21) demonstrated that clinically defined subgroups of MF display different histological features at the initial biopsy. Patients with later progression to a higher disease stage appear to have denser and deeper infiltrates with a higher proliferative index and a higher amount of large cells. However, the impact for the individual prognosis, based only on the histopathological analysis, seems to be limited.

The most common histopathological diagnosis preceding MF in our study cohort was a non-specific dermatitis and atypical lymphocytic infiltration. One patient was initially diagnosed with parapsoriasis en plaques and another with lymphomatoid papulosis. Previous studies have shown that parapsoriasis en plaques have the potential to develop into MF (22) and lymphomatoid papulosis is associated with a higher risk of developing MF (23). The diagnosis of early MF can be very challenging for both clinicians and pathologists, and an accurate diagnosis depends on specific knowledge and long-term experience on both parties.

The histopathological diagnostic criteria of early MF was defined by Kerl & Kresbach (24) and Sanchez & Ackerman (25), and have been validated and refined by

several subsequent larger studies (26–28). Epidermotropism is considered the histopathological hallmark of MF and has been reported in >75% of cases of MF (5, 26, 27). In our study, some degree of epidermotropism was observed in all cases and Pautrier's microabscesses were seen in 37.2%, together with basal alignment of lymphocytes in 39.5%. These findings are in agreement with previous studies (26, 28). In the majority of cases, the dermal infiltrate consisted of a superficial lymphohistiocytic infiltrate composed of small-to-medium-sized lymphocytes with a T-helper phenotype (CD4<sup>+</sup>/CD8<sup>-</sup>). The infiltrate density was mild to moderate and in more than half of the cases the pattern were both band-like and perivascular. This infiltrate pattern in the first biopsy is consistent with previous findings in initial biopsies of patients with MF (21). In almost 60% of the biopsies, some degree of spongiosis was present. In the cases with spongiosis in combination with a minor degree of epidermotronism and lack of Pautrier's microabscesses, the primary pathologist settled on a diagnosis of unspecified dermatitis, which is a well-known phenomenon in diagnosing early-stage MF (5, 29). The majority of patients presenting with dermatitis-like skin symptoms are often treated with topical steroids and the biopsy is taken upon treatment failure. Topical steroids dampen the inflammation, thereby to some extent obscuring the histological findings in early-stage MF. First-line treatment in our cohort consisted in 42% of the patients of topical steroids alone or in combination with PUVA or UVB. This is in line with the EORTC consensus guidelines for treatment of MF/SS in early-stage disease (30). Although PUVA was only used as first-line therapy in one patient, just over half (56%) of the patients eventually received PUVA. The risk of developing PUVA-associated skin cancer, especially non-melanoma skin cancer (NMSC), has primarily been investigated in patients with psoriasis (31). The results are pointing toward an increased risk of NMSC (mainly SCC) in patients who are exposed to high doses of PUVA (31). In addition, an increased risk of melanoma in PUVA-treated patients with psoriasis was reported in studies from the USA, but not in Europe (31). In our cohort 6 patients had NMSC as a secondary malignancy and none developed melanoma during the follow-up period. BCC and SCC were the most frequent secondary malignancies and 4 patients eventually developed NMSC in the phototherapytreated regions. Although 37.2% of our study cohort were diagnosed with a secondary malignancy, this was as expected in this ageing patient cohort and did not exceed cancer rates for this period in the background population (32).

Although this is the first Danish study to fully address clinical, epidemiological and histological data in patients with MF and SS, there are certain limitations that should be emphasized. This study consists of retrospective data, based on a small study cohort from a limited geographical area, and cannot be generalized to other populations. In summary, these results support previous findings and challenges that both clinicians and pathologists experience

when working with patients with CTCL. Presentation of MF and SS are both heterogeneous and may mimic a variety of inflammatory skin diseases, resulting in delayed diagnosis, postponed therapeutic interventions, and a need for future research into diagnostic and prognostic biomarkers.

### **ACKNOWLEDGEMENTS**

The valuable technical assistance by the immunohistochemical team at the Department of Pathology (Næstved, Denmark) is highly appreciated. The authors would also like to thank Peter Lerche for critical proofreading prior to submission.

The authors have no conflicts of interest to declare.

### **REFERENCES**

- 1. Wilcox RA. Cutaneous T-cell lymphoma: 2016 update on diagnosis, risk-stratification, and management. Am J Hematol 2016: 91: 151–165.
- Kempf W, Cerroni L, Jaffe ES, Swerdlow SH, Berti E, Willemze R, et al. The 2018 update of the WHO-EORTC classification for primary cutaneous lymphomas. Blood 2019; 133: 1703–1714.
- Girardi M, Heald PW, Wilson LD. The pathogenesis of mycosis fungoides. N Engl J Med 2004; 350: 1978–1988.
- Nashan D, Faulhaber D Ständer S, Luger TA, Stadler R. Mycosis fungoides: a dermatological masquerader. Br J Dermatol 2006; 156: 1–10.
- Massone C, Kodama K, Kerl H, Cerroni L. Histopathologic features of early (patch) lesions of mycosis fungoides. Am J Surg Pathol 2005; 29: 550–560.
- Kash N, Massone C, Fink-Puches R, Cerroni L. Phenotypic variation in different lesions of mycosis fungoides biopsied within a short period of time from the same patient. Am J Dermatopathol 2016; 38: 541–545.
- 7. Skov AG, Gniadecki R. Delay in the histopathologic diagnosis of mycosis fungoides. Acta Derm Venereol 2015; 95: 472–475.
- Pimpinelli N, Olsen EA, Santucci M, Vonderheid E, Haeffner AC, Stevens S, et al. Defining early mycosis fungoides. J Am Acad Dermatol 2005; 53: 1053–1063.
- Vandergriff T, Nezafati KA, Susa J, Karai L, Sanguinetti A, Hynan LS, et al. Defining early mycosis fungoides: validation of a diagnostic algorithm proposed by the International Society for Cutaneous Lymphomas. J Cutan Pathol 2015; 42: 318–328.
- Olsen E, Vonderheid E, Pimpinelli N, Willemze R, Kim Y, Knobler R, et al. Revisions to the staging and classification of mycosis fungoides and Sezary syndrome: a proposal of the International Society for Cutaneous Lymphomas (ISCL) and the cutaneous lymphoma task force of the European Organization of Research and Treatment of Cancer (EORTC). Blood 2007; 110: 1713–1722.
- van Dongen JJM, Langerak AW, Brüggemann M, Evans PAS, Hummel M, Lavender FL, et al. Design and standardization of PCR primers and protocols for detection of clonal immunoglobulin and T-cell receptor gene recombinations in suspect lymphoproliferations: Report of the BIOMED-2 Concerted Action BMH4-CT98-3936. Leukemia 2003; 17: 2257-2317.
- 12. Talpur R, Singh L, Daulat S, Liu P, Seyfer S, Trynosky T, et al. Long-term outcomes of 1,263 patients with mycosis fungoides and Sezary syndrome from 1982 to 2009. Clin Cancer Res 2012; 18: 5051–5060.
- 13. Desai M, Liu S, Parker S. Clinical characteristics, prognostic factors, and survival of 393 patients with mycosis fungoides and Sézary syndrome in the southeastern United States: a single-institution cohort. J Am Acad Dermatol 2015; 72: 276–285.
- 14. Kim YH, Liu HL, Mraz-Gernhard S, Varghese A, Hoppe RT. Long-term outcome of 525 patients with mycosis fungoides and Sezary syndrome: clinical prognostic factors and risk for disease progression. Arch Dermatol 2003; 139: 857–866.

- Agar NS, Wedgeworth E, Crichton S, Mitchell TJ, Cox M, Ferreira S, et al. Survival outcomes and prognostic factors in mycosis fungoides/Sézary syndrome: validation of the revised International Society for Cutaneous Lymphomas/European Organisation for Research and Treatment of Cancer staging proposal. J Clin Oncol 2010; 28: 4730–4739.
- Eklund Y, Aronsson A, Schmidtchen A, Relander T. Mycosis fungoides: a retrospective study of 44 Swedish cases. Acta Derm Venereol 2016; 96: 669–673.
- Virmani P, Levin L, Myskowski PL, Flores E, Marchetti MA, Lucas AS, et al. Clinical outcome and prognosis of young patients with mycosis fungoides. Pediatr Dermatol 2017; 34: 547–553.
- 18. Olsen EA, Whittaker S, Kim YH, Duvic M, Miles Prince H, Lessin SR, et al. Clinical end points and response criteria in mycosis fungoides and Sézary syndrome: a consensus statement of the International Society for Cutaneous Lymphomas, the United States Cutaneous Lymphoma Consortium, and the Cutaneous Lymphoma Task Force of the European Organisation for Research and Treatment of Cancer. J Clin Oncol 2011; 29: 2598–2607.
- Quaglino P, Pimpinelli N, Berti E, Calzavara-Pinton P, Alfonso Lombardo G, Rupoli S, et al. Time course, clinical pathways, and long-term hazards risk trends of disease progression in patients with classic mycosis fungoides. Cancer 2012; 118: 5830–5839.
- Lindahl LM, Besenbacher S, Rittig AH, Celis P, Willerslev-Olsen A, Gjerdrum LMR, et al. Prognostic miRNA classifier in early-stage mycosis fungoides: development and validation in a Danish nationwide study. Blood 2018; 131: 759–770.
- Wehkamp U, Weichenthal M, Egberts F, Schwarz T, Klapper W, Oschlies I. Clinically defined subgroups of mycosis fungoides display differing histopathological features at initial biopsy. Leuk Lymphoma 2018; 59: 2871–2879.
- Väkevä L, Sarna S, Vaalasti A, Pukkala E, Kariniemi A, Ranki A. A retrospective study of the probability of the evolution of parapsoriasis en plaques into mycosis fungoides. Acta Derm Venereol 2005; 85: 318–323.
- 23. Bekkenk MW, Geelen FA, van Voorst Vader PC, Heule F, Geerts ML, van Vloten WA, et al. Primary and secondary cutaneous CD30(+) lymphoproliferative disorders: a report from the Dutch Cutaneous Lymphoma Group on the long-term follow-up data of 219 patients and guidelines for diagnosis and treatment. Blood 2000; 95: 3653–3661.
- Kerl H, Kresbach H. Lymphoretikuläre Hyperplasien und Neoplasien der Haut. In: Schnyder UW, ed. Spezielle Pathologische Anatomie. Berlin: Springer Verlag, 1979: p. 396–399.
- Sanchez JL, Ackerman AB. The patch stage of mycosis fungoides. Criteria for histologic diagnosis. Am J Dermatopathol 1979; 1: 5–26.
- 26. Naraghi ZS, Seirafi H, Valikhani M, Farnaghi F, Kavusi S, Dowlati Y. Assessment of histologic criteria in the diagnosis of mycosis fungoides. Int J Dermatol 2003; 42: 45–52.
- 27. Nickoloff BJ. Light-microscopic assessment of 100 patients with patch/plaque-stage mycosis fungoides. Am J Dermatopathol 1988: 10: 469–477.
- Santucci M, Biggeri A, Feller AC, Massi D, Burg G. Efficacy of histologic criteria for diagnosing early mycosis fungoides. Am J Surg Pathol 2000; 24: 40-50.
- Guitart J, Kennedy J, Ronan S, Chmiel JS, Hsiegh Y-C, Variakojis D. Histologic criteria for the diagnosis of mycosis fungoides: proposal for a grading system to standardize pathology reporting. J Cutan Pathol 2001; 28: 174–183.
- Trautinger F, Eder J, Assaf C, Bagot M, Cozzio A, Dummer R, et al. European Organisation for Research and Treatment of Cancer consensus recommendations for the treatment of mycosis fungoides/Sézary syndrome – Update 2017. Eur J Cancer 2017; 77: 57–74.
- 31. Archier E, Devaux S, Castela E, Gallini A, Aubin F, Le Maître M, et al. Carcinogenic risks of Psoralen UV-A therapy and Narrowband UV-B therapy in chronic plaque psoriasis: a systematic literature review. J Eur Acad Dermatology Venereol 2012; 26: 22–31.
- 32. Cancer\_Statistics\_Region\_Zealand\_1990\_2016. [Cited 2019 Feb 19]. Available from: http://www.esundhed.dk/sundheds-registre/CAR/CAR01/Sider/Tabel.aspx.