Loss of Bullous Pemphigoid Antigen in Peritumoral Lacunas of Basal Cell Carcinomas

Y. MÉROT, F. FAUCHER, L. DIDIERJEAN and J.-H. SAURAT

Department of Dermatology, University Hospital, Geneva. Switzerland

Mérot Y, Faucher F, Didierjean L, Saurat JH. Loss of bullous pemphigoid antigen in peritumoral lacunas of basal cell carcinomas. Acta Derm Venereol (Stockh) 1984; 64:209-213.

Peritumoral lacunas of basal cell carcinoma (BCC) were for a long time misinterpreted as fixation artifacts. However, recent studies showed that they might be considered as a dynamic process related to degenerescence for the palisade cells. We studied three antigens of the epidermal basement membrane zone—type IV collagen, laminin, and bullous pemphigoid antigen—by indirect immunofluorescence in six cases of basal cell carcinoma. We could observe that type IV collagen as well as laminin were expressed as a linear continuous staining pattern surrounding each of the BCC buds. When there was a peritumoral lacuna, only the stroma side of the lacuna was stained. Bullous pemphigoid antigen abruptly disapperared. The loss of bullous pemphigoid antigen abruptly disapperared. The loss of bullous pemphigoid antigen ingint be related to the lacuna formation. Key words: Pemphigoid antigen: Basal cell carcinoma. (Received July 21, 1983.)

Y. Mérot, Clinique Universitaire de Dermatologie, Hôpital Cantonal Universitaire, 1211 Geneva 4. Switzerland.

Peritumoral lacunas are frequently observed around buds of basal cell carcinomas (BCC) and appear as a clear halo on hematoxylin-eosin sections. Since the first report of Krompecher in 1903, they were considered astechnical artifact related to the fixation methods. This idea persists in some of the most important textbooks of dermatopathology (1, 2, 3). However, peritumoral lacunas can be observed on cryostat sections where there are no similar fixation artifacts.

Umiker & Director (4) first stated that the lacunas could be related to an enzymatic depolymerization process of peritumoral stroma. Pierard & Kint (5), Kint (6, 7) and more recently Franchimont et al. (8) eventually demonstrated that peritumoral lacuna must be interpreted as a dynamic process related to degenerescence of the most peripheral cells of the buds.

Basement membrane zone (BMZ) is a complex structure in which immunostaining procedures identify several components among which bullous pemphigoid antigen (BP Ag), laminin (Lam) and type IV collagen (Coll IV) are the most currently studied.

Bullous pemphigoid antigen is a high molecular weight (220 kd) glycoprotein synthetized by epidermal basal cells (9, 10, 11). Immunoelectronmicroscopic studies have demonstrated that it is localized in the lamina lucida of the basement membrane. BP Ag is also the first antigen appearing in the formation of the BMZ during embryonic life (12) or in the reepithelialization process of wound (13). BP Ag is distinct from laminin which is also localized in the lamina lucida (14, 15) and synthetized by epidermal cells (10). Type IV collagen is localized in the lamina densa of the basement membrane (14, 16) and also synthetized by epidermal basal cells (12, 14).

Since the study of the peritumoral lacunas of BCC may be considered as a good example of carcinoma-stroma interaction, we have studied the expression of the three antigens at this level.

MATERIAL AND METHODS

Antisera

Two sera from patients having bullous pemphigoid were used. One had a titer of 1/100 and the other 1/20 000. The latter has been demonstrated to react with an antigen localized in the lamina lucida by immunoelectronmicroscopy. Both were used diluted 1/10 and 1/100. Rabbit antisera to laminin and type IV collagen were kindly provided by Professor Fusenig, German Cancer Research Center. Heidelberg, FRG, and used at dilution 1/10 (lam.) and 1/100 (coll. IV).

Indirect immunofluorescence

Six human basal cell carcinomas were obtained from excision specimens under local anesthesia with lidocaine 1%. Half of the specimen was proceeded for routine histology. The other half was immediately frozen in liquid nitrogen and stored at -20° C within one or two weeks. They were serially sectioned with a cryostat microtome set at 4 μ m.

The tissue sections were incubated with corresponding antiserum for 30 min at room temperature; after washing fro 30 min in PBS pH 7.2 they were incubated with commercially prepared fluoresceine isothyocyanate (F1TC) labelled sheep anti-rabbit IgG antiserum (Cappel Laboratories, Downing, PA, USA: specific antibody concentration: 0.8 mg/ml; F/P ratio 3.43 mg/g; working dilution in PBS 1/160 to obtain 50 μ g/ml of specific antibodies) for laminin and type 1V collagen, or with commercially prepared FITC labelled goat anti-human IgG anitserum (Hyland, Deerfield, Illinois, USA; specific antibody concentration 1.8 mg/ml; F/P molar ratio 2.2; working dilution in PBS 1/36 to obtain 50 μ g/ml of specific antibodies) for bullous pemphigoid antigen. The slides were then washed for 30 min in PBS and mounted in Fluorep[®]. They were examined with a Zeiss fluorescent microscope equipped for incident illumination.

RESULTS

The hematoxylin-eosin sections showed that the carcinomas were of superficial multicentric type, adenoid type, solid type or shared many of these features. We did not found any histologic evidence of keratinizing differentiation. Only four of the six carcinomas showed peritumoral lacunas.

Laminin and type IV collagen. Lam. and coll. IV immunoreactivities were similar in all BCC examined: both antigens were detected surrounding each aggregate of tumorous cells as an homogenous and continuous line. There was no staining within the carcinomatous buds. At the side of peritumoral lacunas, lam. and coll. IV immunoreactivities were detected only on the stromal side of the lacuna. We did not find any cytoplasmic staining.

Bullous pemphigoid antigen. BP Ag immunoreactivity showed several aspects. In the absence of peritumoral lacuna either a continuous or discontinuous linear pattern surrounding each carcinomatous buds or a granular pattern along the BMZ or an absence of the BP immunoreactivity (Fig. 1).

Moreover, some of the BCC cells showed a cytoplasmic staining pattern. This cytoplasmic BP Ag immunoreactivity could be seen either in peripheral cells which have close contacts with the basement membrane or in a central position. This pattern did not correlate with a particular histologic type of BCC. In a given specimen only a few buds showed this cytoplasmic BP Ag immunoreactivity.

At the level of the peritumoral lacuna, when the stroma separated from the carcinomatous epithelial proliferation an abrupt loss of the BP Ag immunoreactivity was always observed (Fig. 2). All along the lacunas we could observe BP Ag immunoreactivity neither along the epithelial side nor along the stromal side of the BCC buds. this contrasted with the expression of the lam. and coll. IV at the stromal side of the lacunas.

DISCUSSION

Several workers had already studied the expression of BMZ antigens around BCC carcinomas but little attention was given to the peritumoral lacunas. Weber et al (17), Van

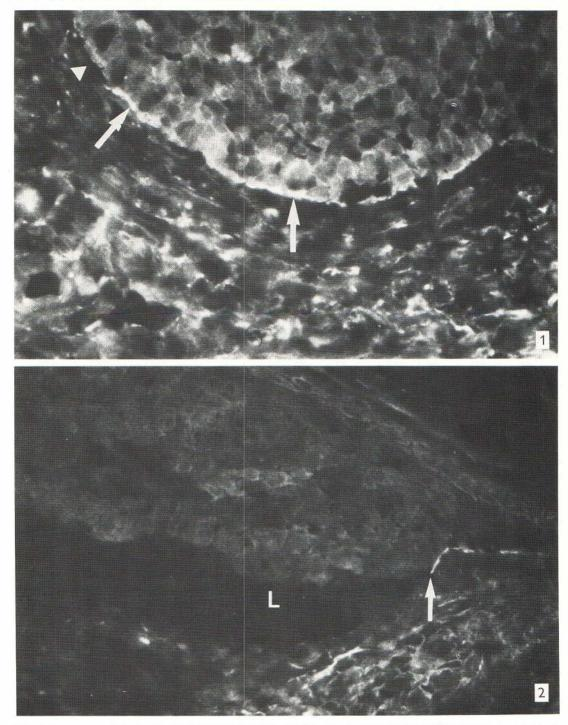

Fig. 1. Bullous pemphigoid antigen is present (\rightarrow) or not (\blacktriangle) along the carcinoma-stroma junction of BCC. \times 500. *Fig. 2.* Bullous pemphigoid antigen: abrupt loss of the antigen immunoreactivity (\rightarrow). *L.* lacuna. \times 300.

212 Y. Mérot et al.

Cauwenberge et al. (18) reported that coll. IV and lam. were normally expressed in BCC, a fact that we could confirm in this study. As far as BP Ag is concerned the results of several groups were different. De Moragas, Winkelmann & Jordon (19), Tosca et al. (20) have found a persistence of BP Ag, although variable and faint. In contrast, Stanley et al. (21) reported a total loss of BP antigenicity in BCC.

Our study focused on the peritumoral lacuna and adds several points to this issue: (i) A loss in BP immunoreactivity might be observed in several types of BCC: superficial multicentric, adenoid, solid or an admixture of these aspects, representing distinct types of BCC differentiation. This is of interest since Stanley et al. (13, 21) postulated that BP Ag might be required for differentiation of basal cells.

(ii) With one of the sera used in this study a cytoplasmic staining of BCC has been observed. This has been previously reported once by De Moragas, Winkelmann & Jordon (19), but not by others (22, 20). That a cytoplasmic staining was not reported in all the studies might be related to the recently recognized heterogeneity of BP Ag (23) and the BP sera used might not be directed to the same antigenic determinant. Moreover, a cytoplasmic expression might be related to a retention of BP Ag within the carcinomatous cells, illustrating therefore a defect in the excretion of the glycoprotein.

(iii) The immunomapping of BMZ antigens at the level of the lacuna showed that lam. and coll. IV were always detected around carcinomatous buds. Both were observed as a linear continuous pattern along the carcinoma stroma junction. This is in agreement with previous works of Weber et al. (17), Stanley et al. (21) and more recently Van Cauwenberge et al. (18). When the tumoral proliferation separated from the stroma these two antigens were still expressed along the stromal side of the lacunas. The immunostaining picture resembles that of the junctional type of congenital epidermolysis bullosa (24). Its constant character indicates that the lacunas are not processing artifacts but rather represent a specific defect in basal cell adhesion to the BCC.

(iv) BP Ag was constantly absent and/or abruptly lost at the level of the lacuna. Stanley et al. (21) did not indicate wheter zones of loss in BP Ag immunoreactivity actually corresponded to lacunas. Therefore, the constant lack of BP Ag at the level of the lacunas might be regarded as a secondary event, the degenerated cells not being able to synthetize and excrete BP Ag. However, all the synthetic functions of the peripheral BCC cells bording a lacuna do not seem to be lost since we recently demonstrated that a specific basal cell protein—the skin calcium binding protein—remained expressed within BCC peipheral cells at the level of the lacuna (22). This could also be due to a difference in the turnover rate of both proteins. A similar interpretation could apply to the peristence of lam. and col. IV which are also secreted by basal cells.

Whether the BP Ag loss is primarily repsonsible for the split is not established. However, Stanley et al. (25) have clearly demonstrated the role of BP Ag in the attachment process of the basal cell to the basement membrane. It is possible that this antigenic loss might imply impairment of the adhesion process and then the formation to the peritumoral lacunas. In that sense the peritumoral lacunas of BCC might represent a model for the study of the role of each biochemical component in the adhesion of basal cells to the BMZ structures.

REFERENCES

- 1. Gray HR. Benign and malignant epithelial tumors. In: Graham JM. Johnson WC, Helwig ER, eds. Dermal pathology. Harper & Row, 1972: 533-560.
- Lever WF, Schaumburg-Lever G. Histopathology of the skin. 5th ed. Philadelphia: J. P. Lippincott Company, 1975.
- 3. Lund HZ. Tumors of the skin. Washington DC: Armed Forces Institute of Pathology, 1957.

- 4. Umiker W, Director W. Fibrosing basal cell epithelioma. Arch Dermatol 1954; 69: 486-493.
- 5. Pierard J, Kint A. Étude histochimique de quelques enzymes dans l'épithélioma basocellulaire. Arch Belg Dermatol Syphiligr 1966; 22: 109–121.
- 6. Kint A. Die Histogenese des Basalioms. Hautarzt 1974; 25: 521-527.
- 7. Kint A. Pathology of basal cell epithelioma. In: Andrade R. Gumport SL. Popkin GL, Rees TD, eds. Cancer of the skin. Philadelpia: WB Saunders Company, 1976: 845–882.
- Franchimont C, Pierard GE, Van Cauwenberge D, Damseaux M, Lapiere Cm. Episodic progression and regression of basal cell carcinomas. Br J Dermatol 1982; 106: 305–310.
- Stanley JR, Hawley-Nelson P, Yusap SM, Shevach EM, Katz SI. Characterization of bullous pemphigoid antigen: A unique basement membrane protein of stratified squamous epithelia. Cell 1981: 24: 897–903.
- Stanley JR, Hawley-Nelson P, Yaar M, Martin GR, Katz SI. Laminin and bullous pemphigoid antigen are distinct basement membrane proteins synthetized by epidermal cells. J Invest Dermatol 1982; 78: 456–459.
- 11. Woodley D, Didierjean L, Regnier M, Saurat JH, Prunieras M. Bullous pemphigoid antigen synthetized in vitro by human epidermal cells. J Invest Dermatol 1980; 75: 148-151.
- 12. Briggaman RA. Basement membrane formation and origin with special reference to the skin. Front Matrix Biol 1981; 9: 142–154.
- 13. Stanley JR, Alvarez OM, Bere W, Eaglestein WH, Katz SI. Detection of basement membrane zone antigens during epidermal wound healing in pigs. J Invest Dermatol 1981; 77: 240–243.
- Foidart JM, Yaar M. Type IV collagen, laminin, and fibroenectin at the dermoepidermic junction. Front Matrix Biol 1981; 9: 175–188.
- Foidart JM, Bere EW, Yaar M, Rennard SI, Gullino M, Martin GR, Katz SI. Distribution and electron microscopic localization of laminin, a non collagenous basement membrane glycoprotein. Lab Invest 1980; 42: 336–342.
- Yaoita H, Foidart JM, Katz SI. Localization of the collagenous component in skin basement membrane. J Invest Dermatol 1978; 70: 191-193.
- Weber L, Krieg T, Muller PK, Kirich E, Timpl R. Immunofluorescent localization of type IV collagen and laminin in human skin and its application in junctional zone pathology. Br J Dermatol 1982; 106: 267-273.
- Van Cauwenberge D, Pierard GE, Foidart, JM, Lapiere CM. Immunohistological localization of laminin, type IV and type V collagen in basal cell carcinoma. Br J Dermatol 1983; 108: 163–170.
- De Moragas Jm, Winkelmann RK, Jordan RE. Immunofluorescence of epithelial skin tumors. II. Basement membrane. Cancer 1970; 25: 1404–1407.
- Tosca A, Varelzidis A, Nicolis G, Hadzis J. Stratigos J, Capetanakis J. Antigenic alterations in tumors of epidermal origin. Cancer 1980; 45: 2284-2290.
- Stanley JR, Beckwith JB, Fuller RP, Katz SI. A specific antigenic defect of the basement membrane is ofund in basal cell carcinoma but not in other epidermal tumors. Cancer 1982; 50: 1486-1490.
- Mérot Y, Didierjean L, Saurat JH. Skin calcium binding protein immunoreactivity in basal cell carcinomas. Br J Dermatol 1983; 109: 383-391.
- 23. Zhu XJ, Bystryn JC. Heterogeneity of pemphigoid antigens, J Invest Dermatol 1983; 80: 16-20.
- 24. Hintner H, Stingl G, Schuler G, Fritsch P, Stanely JR, Katz S, Wolff K. Immunofluorescence mapping of antigenic determinants within the dermal epidermal junction in mechano-bullous disease. J Invest Dermatol 1981; 76: 113–118.
- 25. Stanley JR, Foidart JM, Murray JC, Martin GR, Katz SI. The epidermal cell which selectively adheres to a collagen substrate is the basal cell. J Invest Dermatol 1980; 74: 54-58.