Biochemical Characterization and Tissue Distribution of the Scleredema in a Case of Buschke's Disease

GÖSTA ROUPE,¹ TORVARD C. LAURENT,² ANDERS MALMSTRÖM,³ MART SUURKÜLA⁴ and BENGT SÄRNSTRAND⁵

¹Departments of Dermatology and ⁴Pathology, Sahlgren's Hospital University of Gothenburg, Gothenburg, ²Department of Medical and Physiological Chemistry, University of Uppsala, Uppsala, ³Department of Physiological Chemistry, University of Lund, Lund, and ⁵AB Draco, Research and Development Department, Lund, Sweden

rand B. Biochemical character-

Roupe G, Laurent TC, Malmström A, Suurküla M, Särnstrand B. Biochemical characterization and tissue distribution of the scleredema in a case of Buschke's disease. Acta Derm Venereol (Stockh) 1987; 67: 193–198.

Biopsies from a patient with a longstanding form of scleredema adultorum Buschke were analysed for morphological and biochemical changes in the dermal connective tissue. By light microscopy the tissue changes were located to the deep part of the reticular dermis. Therefore dermal tissue was separated into a superficial and a deep part and analysed biochemically. By this procedure it was possible to show that the concentration of hyaluronan in the deep part of the dermis was increased. The urinary excretion of methylimidazole acetic acid, an indicator of the mast cell mass in the body, was also elevated. *Key words: Scleredema adultorum Buschke; Biochemistry; Histopathology.* (Received June 2, 1986.)

G. Roupe, Department of Dermatology, Sahlgren's Hospital, S-413 45 Göteborg, Sweden.

Scleredema adultorum Buschke is a dermal connective tissue disease of unknown etiology. A progressive swelling and nonpitting induration of the skin is characteristically starting on the posterior part of the neck and shoulders. The patients are often obese and have longstanding diabetes often resistant to antidiabetic therapy. They also have a high incidence of cardiovascular disease. The scleredema usually starts within a few days up to six weeks after a trauma or a streptococcal infection and progresses for two weeks up to three months. The disease may resolve after a few months, but in some cases it may last for decades. Cases with diabetes may have scleredema indefinitely (1).

Histologically the collagen bundles in the dermis are separated by a material, which is removed after hyaluronidase digestion, suggesting an increase in hyaluronan (hyaluronic acid) or chondroitin sulphate-containing proteoglycans (2). Histochemical analysis of the skin has shown an increase in collagen and glycosaminoglycans, proportional to the increase in skin thickness (3). In the present report we present clinical, histological and biochemical observations on a case of scleredema adultorum Buschke associated with diabetes mellitus.

MATERIAL AND METHODS

Patient

A 50-year-old obese man with a three-year history of diabetes mellitus was treated with insulin. He had a history of claudicatio intermittens. Four months before the skin disease started the patient had received a blunt blow on the back of the neck with an accompanying skin sore. On examination the patient had a reddened, aching, hard, swollen and non-pitting skin lesion at the back of his neck, shoulders and upper back. The scleredema has now been present for more than four years; the patient has still pain within his shoulders but the redness and scleredema has successively decreased.

Laboratory data

Morning blood sugar was approximately 10 mmol/l (normal 3.9–5.8 mmol/l). The concentration of serum cholesterol was slightly elevated, 13 mmol/l (normal 3.2–9.6 mmol/l) as well as that of serum triglycerides, 9.1 mmol/l (normal 0.2–2.8 mmol/l).

Immune electrophoresis and analysis of lgE were within normal limits.

Liver scintigraphy showed a liver of normal size. The ECG was abnormal with sinus rythm and left anterior hemiblock. X-ray of the cervical spine was normal.

Histamine turnover

The urinary excretion of the main metabolite methylimidazole acetic acid (MeImAA) is a good indicator of the total histamine turnover in the body (4). Urine was collected on two consecutive days. To avoid bacterial growth, hydrochloric acid was added to obtain a pH of less than 2. During the days of urine collection, a standardized diet with a defined low histamine content was given (5). MeImAA was measured by high performance liquid chromatography (6). The result is given as the mean value of the two days of urine collection and expressed as mg/24 h.

Histological examination

Punch biopsies from normal and lesional skin and a knife biopsy from lesional skin were available for examination. Tissue specimens were fixed in a formalin-sublimate-acetic acid solution according to Stieve (7) and stained with haematoxylin-eosin, PAS-Alcian blue. Giemsa and toluidine blue at pH 4 and with Alcian blue at pH 0.5 and 2.5. The last two stainings were also applied after digestion with bovine testicular hyaluronidase (8).

Biochemical analysis

Punch biopsies, 4 mm in diameter, were taken at different occasions from the same lesional skin area on the upper back. Control biopsies were also taken from a clinically uninvolved skin area below the involved skin. The fresh biopsy material was trimmed of subcutaneous fat. The punches were cut in two pieces, one of which approximately represented the superficial two thirds of the biopsy and the other the remaining deep one third. The biopsies were weighed directly after sampling.

Each cylindrical piece was divided into two symmetrical halves along its long axis. The half destined for biochemical analysis was weighed wet and immediately thereafter frozen in isopentaneliquid nitrogen and kept at -70° C until used. The other half was processed as above for control histological examination.

Before the biochemical analysis the biopsies were freeze-dried until constant weight was obtained. The dry samples were delipidated by extraction with 5 ml chloroform-methanol (3:1) at 22°C. The extraction was repeated three times. Water and fat content was calculated as the loss of weight during freeze-drying and extraction, respectively. The punches were subjected to digestion with 20 units of papain (EC 3.4.22.2) in 0.05 M phosphate buffer pH 7.0 containing 0.01 M cystein hydrochloride and 0.01 M Na₂-EDTA at 65°C for 6 h. The digest was applied to a column of DEAE-cellulose in acetate form. The column was washed with 7 volumes of 0.2 M and 0.4 M acetate/pyridine buffer pH 5.0. Hyaluronan was eluted with 7 volumes of 1.2 M acetate/pyridine buffer pH 5.0 (9). The amounts of

	Punch weight (ww mg)	Water (% ww)	Fat (% ww)	Hydroxyproline (µg/mg dw)	Hexosamine in hyaluronan (µg/mg dw)	Hexosamine in sulphat ed glycosaminoglycans (µg/mg dw)
Scleredema						
Superficial layer	22.0	69	2.0	113	3.3	1.0
Deep layer	13.4	69	2.2	140	5.8	1.8
Normal skin						
Superficial layer	13.4	73	0.7	104	3.4	1.5
Deep layer	5.8	63	2.2	118	2.3	2.2

Table 1. Biochemical characterization of the scleredema

The figures are the mean values of two biopsies. The superficial layer constitutes two-thirds of the biopsy and the deep layer one third. ww = wet weight. dw = dry weight.

hyaluronan and sulphated glycosaminoglycans were expressed as hexosamine contents in the fractions as determined by Elson-Morgan procedure after hydrolysis in 6 M hydrochloric acid for 8 h at 100°C and subsequent removal of the acid by freeze-drying (10).

Collagen was estimated from the hydroxyproline concentration in the digest. This was determined according to Stegemann (11) after hydrolysis in 6 M hydrochloric acid at 100° C for 17 h.

Hyaluronan was also determined by a specific radioassay (12). Biopsies taken at a separate occasion were not divided into a superficial and deep part. They were kept in 80% ethanol until analysed. After drying they were suspended in 0.5 ml of 0.1 M phosphate buffer pH 6.0 containing 0.005 M cystein hydrochloride, 0.005 M Na₂-EDTA and 1 M sodium chloride. They were digested for 24 h at 60°C with 12 units of papain and dialysed for 48 h against 0.025 M phosphate buffer, pH 7.0, containing 1.5 M sodium chloride and 0.0067 M iodoacetic acid. The latter was added to inactivate the papain. Small precipitates were removed by centrifugation before hyaluronan was determined on the supernatant (12).

RESULTS

Physical observations

The punch biopsies from lesional skin demonstrated an about two-fold increased thickness of the dermis and a two-fold increase in wet weight (Table I). Moreover, the biopsied tissue cylinders from the lesioned skin did swell noticeably when removed.

Light microscopic examination of skin biopsies revealed a thickened reticular dermis, where the collagen bundles in the deep part of the biopsy were markedly separated by faintly stained basophilic material (Figs. 1 and 2). The superficial two-thirds of the reticular and papillary dermis, on the other hand, appeared essentially normal in structure.

The collagen fibres stained normally throughout the dermis with the haematoxylin-eosin and Alcian-blue methods. There was no obvious remodelling of the collagenous fibre framework so as to suggest the formation of new collagen. The interfibrillar material in the deep dermis stained positively with Alcian blue at pH 2.5 but not at pH 0.5. The staining with Alcian blue at 2.5 was extinguished by testicular hyaluronidase digestion. A sparse perivascular lymphocytic infiltration was noticed in the superficial dermis. There was no inflammatory reaction in the deep dermis but the number of mast cells was possibly increased.

The control histological examination of the punch biopsies confirmed a satisfactory division of the tissue cylinders in a superficial and a deep part and that the deep part reached subcutis.

Biochemical analysis

The results of the biochemical analysis are presented in Table I. The concentrations of water, fat and collagen (hydroxyproline) were essentially the same in the affected and unaffected areas of the skin. The concentrations of hyaluronan and sulphated glycosaminoglycans expressed on a dry weight basis were also the same in normal and diseased skin with one exception. There was approximately twice as much hyaluronan in the deep layer of the dermis in scleredema compared to the control.

Hyaluronan was also analysed separately by a radioassay on whole biopsies. Two analyses on skin lesions gave 1.7 and 2.0 μ g/mg wet weight while control biopsies on normal skin gave 0.8 and 0.9 μ g/mg wet weight. The biopsies from the pathological skin were two-fold increased in thickness and weight and therefore the total amount of hyaluronan was about four times greater in the pathological case.

A slight increase of the main histamine metabolite MeImAA, 6.9 mg/24 h, was found. Normal values are 2.6 mg \pm 1.3 mg (mean \pm SD).

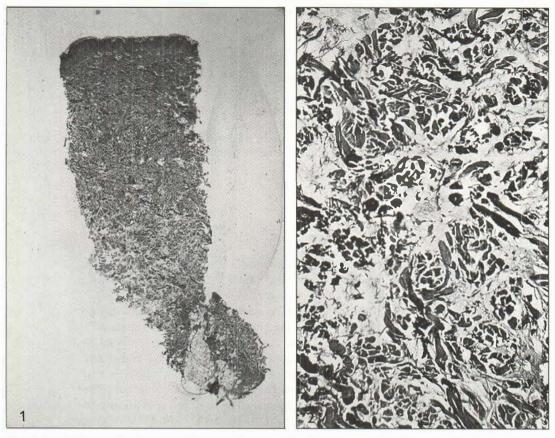

Fig. 1. Punch biopsy of lesional skin. Overview demonstrating the separation of collagen bundles in the lower part of dermis (PAS-Alcian blue $\times 10$).

Fig. 2. Close up showing faintly stained interfibrillar substance (PAS-Alcian blue ×70).

DISCUSSION

This patient has a skin lesion typical for scleredema adultorum Buschke. When studied, he had a two-fold increase in thickness and in the wet weight of the skin of the involved area compared to normal areas. The morphological analysis indicated that accumulation of polysaccharide especially in the deep dermis could be responsible for the observed tissue change. This seemed to be at variance with those of most other authors who claim, on the basis of morphological results, that the changes occur both in superficial and deep dermis (3, 13, 14, 15).

When analysed biochemically the superficial layer of the lesion had essentially the same composition as normal skin (Table I), corroborating the morphological observations. However, taking into account the increase in volume of the superficial layer it must contain twice as much polysaccharide as normal skin. The large biochemical change in the skin lesion was found in the deep zone, where the hyaluronan concentration was doubled and the total amount of hyaluronan was four-fold that of the normal skin. This local variation between superficial and deep layers of the dermis has not been described before. As far as we know, nobody has previously compared the biochemical composition of deep

and superficial layers in scleredema, nor compared scleredematous skin with unaffected skin in the same patient. In the light of our results earlier reports on slight or absent histological and biochemical changes in clinically evidently affected skin might be explained by insufficient depth of the biopsy.

The data on increased hyaluronan concentration in the scleredematous skin was confirmed by independent measurements using a completely different technique, which is now available (12). The results are not directly comparable because the latter analyses were made on whole biopsies taken at a different time and the results were related to wet weight of the samples rather than the dry weight. However, if one recalculates the data in Table I to a wet weight basis, the hyaluronan concentration becomes approximately two-fold higher than that obtained by the radioassay. This discrepancy, whether methodological or due to biological variation, does not invalidate the conclusion that the scleredematous skin biopsies have a higher hyaluronan concentration than the normal ones.

Hyaluronan confers an osmotic swelling pressure to the tissue (16). This is resisted by the collagen framework. In cases when the concentration of hyaluronan is increased one should expect an increased swelling pressure. This was demonstrated when the punches were extracted and the involved skin swelled quite markedly. The increased pressure could influence the pain receptors and be the reason for the sensation of pain noted by the patients.

The mechanism behind the relative increase in hyaluronan concentration is unknown. Scleredema often starts with an infection or a trauma. The resulting inflammatory response stimulates fibroblast growth as well as synthesis. Fibroblast cultures established from involved areas show a considerably higher synthesis of hyaluronan than those from uninvolved areas (17). It is noteworthy that the increased accumulation is retained even after subculture. This suggests that the fibroblasts even in the absence of inflammatory stimulation are capable of an increased synthesis of hyaluronan (17). The patients often have diabetes. Fibroblasts from diabetics secrete a different proportion of heparan sulphate and dermatan sulphate (18). It is therefore possible that the diabetes of these patients influence the composition of the connective tissue.

In our study only a weak inflammatory reaction was noted in the otherwise normal superficial dermis. However, histological examination indicated a possible increase in the number of mast cells in the lower part of the dermis. This corroborated with an increased urinary excretion of MeImAA (4). This may point towards a relationship between mast cells and the metabolism of hyaluronan. It is therefore interesting to note that Bjermer et al. (19) found a relationship between number of mast cells and hyaluronan concentration in bronchoalveolar lavage fluid from patients with sarcoidosis.

ACKNOWLEDGEMENT

This project has been supported by research grants from the Swedish Medical Research Council (03X-4; 7479).

REFERENCES

- Cantwell AR, Kelso DW. Histologic observations of pleomorphic Corynebacterium-Lke microorgenisms in diabetic scleredema adultorum. Cutis 1980; 26: 575-583.
- Fleischmajer R, Perlish JS. Glycosaminoglycans in scleroderma and scleredema. J Invest Dermatol 1972; 58: 129–132.
- Fleischmajer R. Faludi G, Krol S. Scleredema and diabetes mellitus. Arch Dermatol 1970; 101:21-35.
- Granerus G, Olafsson JH, Roupe G. Studies on histamine metabolism in mastocytosis. J Invest Dermatol 1983; 80:410-416.

- 5. Granerus G. Urinary excretion of histamine, methylhistamine and methylimidazoleacetic acid in man under standardized dietary conditions. Scand J Clin Lab Invest 1968; suppl. 104:59-68.
- 6. Granerus G, Wass U. Urinary excretion of histamine, methylhistamine and methylimidazoleacetic acid in mastocytosis: comparison of new HPLC methods with other present methods. Agents Actions 1984: 14: 341-345.
- 7. Romeis B. Mikroskopische Technik. 15 Auflage. R. Oldenburg, München 1948.
- Luna LG (ed.) Manual of histologic staining methods of the Armed Forces Institute of Pathology, 3rd ed. New York, McGraw-Hill Book Company 1968.
- 9. Uldbjerg N, Ekman G, Malmström A, Olsson K, Ulmsten U. Ripening of the human cervix related to changes in collagen, glycosaminoglycan and collagenolytic activity. Am J Obstet Gynecol 1983; 147: 662-666.
- Antonopoulus CA, Gardell S, Szirmai JA, de Tyssonsk R. Determination of glycosaminoglycans (mucopolysaccharides) from tissues on the microgram scale. Biochim Biophys Acta 1964; 83: 1-19.
- 11. Stegemann H, Stalder K. Determination of hydroxyproline. Clin Chim Acta 1967; 18: 267-273.
- 12. Laurent UBG, Tengblad A. Determination of hyaluronate in biological samples by a specific radioassay technique. Anal Biochem 1980; 109: 386-394.
- 13. Cohn BA, Wheeler CE, Briggaman A. Scleredema adultorum of Buschke and diabetes mellitus. Arch Dermatol 1970; 101:27-35.
- 14. Fleischmajer R, Lara JV. Scleredema. A histochemical and biochemical study. Arch Dermatol 1965; 92:643-652.
- Carrington PR, Sanusi ID, Winder PR, Turk LL, Jones C, Millikan LE. Scleredema adultorum. Int J Dermatol 1984; 23: 514–522.
- Comper WD, Laurent TC. Physiological function of connective tissue polysaccharides. Physiol Rev 1978; 58: 255-315.
- 17. Christy W, Buckingham RB, Barnes EL, Prince RK. Scleredema adultorum of Buschke: A clinical, pathologic, and cell culture study of two patients. J Rheumatol 1983; 10: 595-601.
- Silbert C, Kleinman HK. Studies of cultured human fibroblasts in diabetes mellitus. Changes in heparan sulfate. Diabetes 1979; 28: 61-64.
- Bjermer L, Engström-Laurent A, Thunell M, Hällgren R. Mastocytosis in bronchoalveolar lavage fluid from patients with sarcoidosis is related to increased lavage levels of hyaluronic acid, a potential marker of fibroblast activation. Submitted.